

# Magnetic Resonance Imaging of Axial and Peripheral Disease in Psoriatic Arthritis: A Report From the 2020 GRAPPA Annual Meeting

Walter P. Maksymowych<sup>1</sup>   and Mikkel Østergaard<sup>2</sup> 

**ABSTRACT.** Psoriatic arthritis (PsA) presents with diverse features of musculoskeletal inflammation that affect both axial and peripheral joints as well as entheses, tenosynovium, and bursae. Magnetic resonance imaging (MRI) is the imaging modality that is uniquely capable of identifying pathology in all these structures. The Group for Research and Assessment of Psoriasis and Psoriatic Arthritis (GRAPPA) Magnetic Resonance Imaging Working Group has increasingly explored diverse MRI methodologies for the purposes of quantifying inflammatory and structural abnormalities in clinical trials and research. The 2020 GRAPPA virtual workshop presented an opportunity to review progress in the field, summarize the status of MRI scoring systems developed for PsA, and review representative patient cases.

*Key Indexing Terms:* GRAPPA, MRI, psoriasis, psoriatic arthritis

## Magnetic Resonance Imaging for Axial Inflammation and Structural Damage Evaluation

While there are internationally standard criteria for axial spondyloarthritis (SpA) and ankylosing spondylitis (AS),<sup>1,2</sup> there is a lack of consensus on how the axial phenotype of psoriatic arthritis (PsA) should be defined. Axial involvement in PsA has been diagnosed using one or more of a variety of criteria: back/buttock pain above a certain level, the Bath Ankylosing Spondylitis Disease Activity Index above a certain level, axial SpA (axSpA) or AS criteria, characteristic findings on radiography, and presence of inflammation or damage seen on magnetic resonance imaging (MRI) of sacroiliac joints (SIJs) or spine.<sup>3</sup> The lack of consensus on the definition also causes the prevalence of axial PsA to be reported very differently, from 2% to 5% in early disease and up to 75% in late advanced disease.<sup>3,4</sup> Nevertheless, there is international consensus that axial involvement is a very important manifestation of PsA that requires dedicated assessment and management.<sup>5</sup> The challenges of identifying the axial

phenotype of PsA include the following: nonspecific clinical or laboratory methods/tools and clinical features (especially the presence of back pain), the low frequency of HLA-B27 in patients with PsA, and low sensitivity of C-reactive protein (CRP).<sup>5</sup> It is logical to turn to imaging, which allows direct visualization of axial disease.<sup>6</sup> It is well known that conventional radiography of the SIJs and spine can visualize the late signs of axial disease, and that in PsA, radiography is more likely to demonstrate asymmetrical sacroiliitis and syndesmophytes, as well as spinal changes without abnormalities in the SIJ, as compared to what is seen in AS.<sup>7</sup> MRI is considerably more sensitive for detecting sacroiliitis than radiography, and clinical assessment of sacroiliitis and the presence of HLA-B27 are poor predictors of MRI-diagnosed sacroiliitis, which are frequent even in patients without symptoms of back pain.<sup>8</sup> Thus, MRI is the most appropriate imaging modality for ascertaining the presence of axial disease in PsA, but since MRI studies of spine and SIJs in PsA populations are still relatively few, more research is needed to clarify how best to diagnose and monitor axial PsA by MRI.

These challenges to diagnosis were highlighted in the first case presentation of a 50-year-old female with a 20-year history of inflammatory-type back pain unresponsive to nonsteroidal antiinflammatory agents. She had become disabled and was walking with the aid of a stick. Physical examination revealed psoriasis (PsO) on the sole of the left foot and painful movement of the thoracolumbar spine. HLA-B27 was positive, CRP was 25 mg/L, pelvic radiograph was reported as normal, and spinal radiograph reported degenerative disc disease (DDD). MRI of the SIJ was unremarkable, whereas imaging of the spine demonstrated numerous large vertebral corner and endplate inflammatory lesions on the short-tau inversion recovery (STIR), a water-sensitive MRI sequence (Figure 1). The T1-weighted sequence demonstrated numerous vertebral corner and endplate

*As part of the supplement series GRAPPA 2020, this report was reviewed internally and approved by the Guest Editors for integrity, accuracy, and consistency with scientific and ethical standards.*

<sup>1</sup>W.P. Maksymowych, FRCP, Department of Medicine, University of Alberta, Edmonton, Alberta, Canada; <sup>2</sup>M. Østergaard, MD, PhD, DMSc, Copenhagen Center for Arthritis Research (COPE CARE), Center for Rheumatology and Spine Diseases, Centre of Head and Orthopaedics, Rigshospitalet, Glostrup, and Department of Clinical Medicine, University of Copenhagen, Copenhagen, Denmark.

*The authors declare no relevant conflicts of interest for this work.*

*This paper does not require institutional review board approval. Patients gave written informed consent was received.*

*Address correspondence to Dr. W.P. Maksymowych, 568 Heritage Medical Research Building, University of Alberta, Edmonton, AB T6R 2G8, Canada. Email: walter.maksymowych@ualberta.ca.*



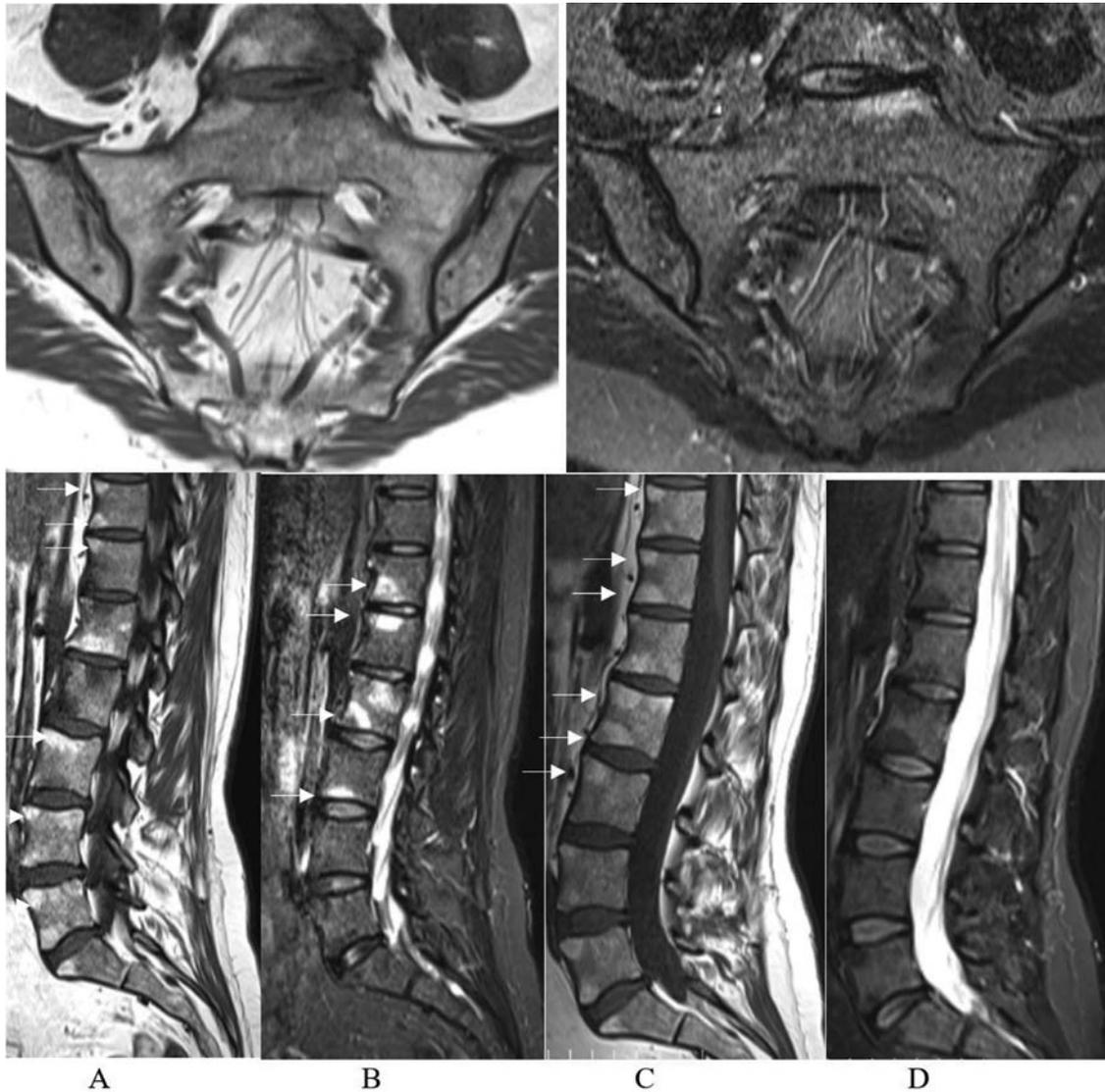

**Figure 1.** A 50-year-old female with inflammatory back pain and skin psoriasis. The upper panel illustrates normal T1W (left) and STIR (right) MRI scans of the sacroiliac joints. The lower panel illustrates T1W (A and C) and STIR (B and D) scans before (A and B) and after (C and D) treatment with a bDMARD. White arrows indicate regions of fat metaplasia on the T1W scans and bone marrow edema on the STIR scans. bDMARD: biologic disease-modifying antirheumatic drug; MRI: magnetic resonance imaging; STIR: short-tau inversion recovery; T1W: T1-weighted.

fat lesions with little evidence of endplate irregularity and loss of disc height that would characterize DDD. This patient's symptoms and functional impairment resolved completely with institution of biologic disease-modifying antirheumatic drug therapy (bDMARD) and the MRI demonstrated resolution of inflammatory lesions (Figure 1).

In the second case presentation, a 59-year-old female presented with interscapular pain for 3 months of a persistent nature, which was more evident at night. She had PsO of elbows and knees, CRP was 11.2 mg/L, and HLA-B27 was negative, and she had normal pelvic and spinal radiographs. MRI of the pelvis was normal, whereas MRI of the thoracic spine revealed a focal area of intense osteitis in the thoracic spine (Figure 2). Computed tomography-guided biopsy was conducted for assessment of sepsis but was negative for bacteria. She received

numerous courses of antibiotics with no benefit. Combined evaluation of the STIR and T1-weighted MRI scans indicates extensive vertebral bone marrow edema (BME) and vertebral corner erosive changes limited to 3 thoracic vertebrae. However, there is also evidence of intervertebral ankylosis. The patient responded well to bDMARD therapy.

These cases highlight the importance of new studies assessing the presenting features of the axial phenotype in cohorts of patients with PsO and undiagnosed back pain. Imaging assessment will require the evaluation of both SIJ and spine and the application of standardized definitions for MRI lesions, as recently reported by the Assessments in Spondyloarthritis international Society.<sup>9</sup> In addition, scoring methodologies documenting both inflammatory and structural lesions at specific anatomical locations will provide insights into the evolution of



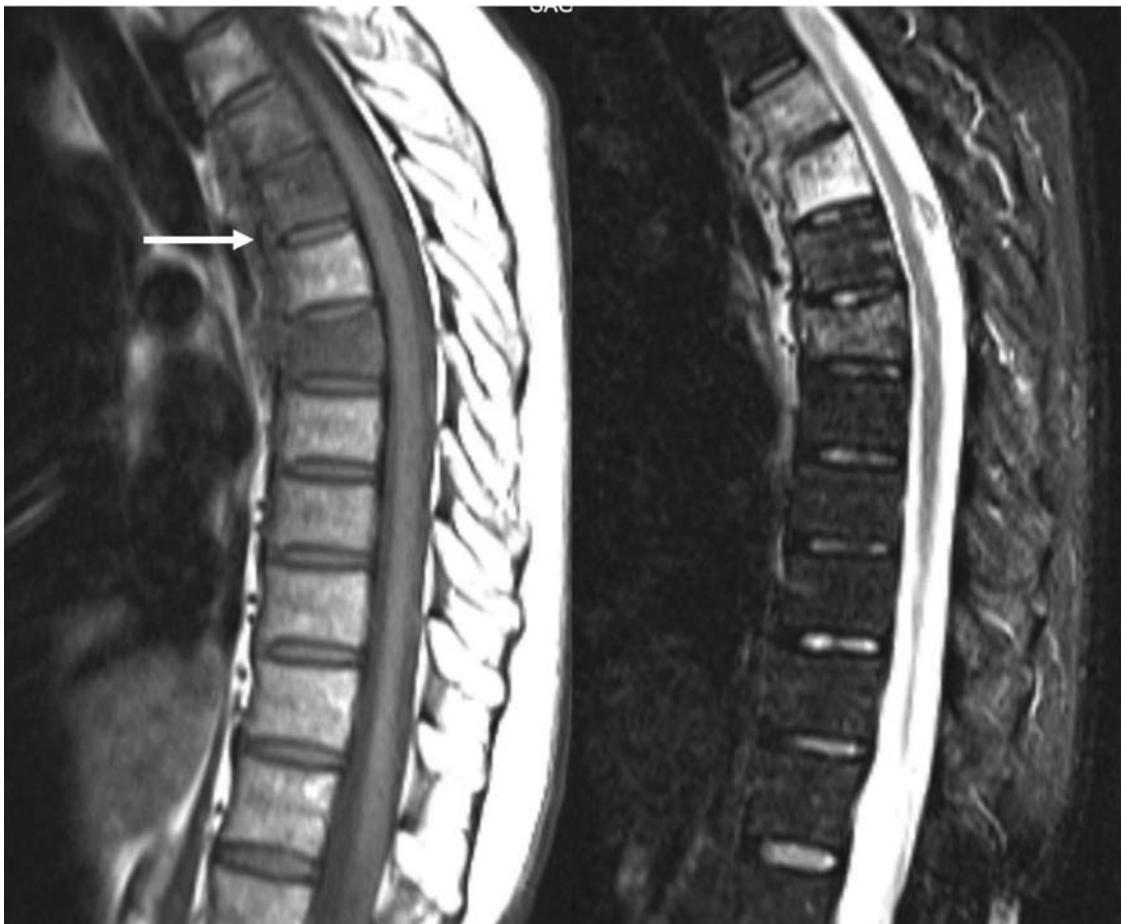

Figure 2. A 59-year-old female with interscapular pain for 3 months duration and skin psoriasis. The T1-weighted scan on the left illustrates a region of intervertebral ankylosis (white arrow). Short-tau inversion recovery scan on the right illustrates 2 vertebrae with bright signal indicative of bone marrow edema.

and associations between different types of lesions. For the SIJs, the Spondyloarthritis Research Consortium of Canada MRI inflammation and structural scores are validated methods that have been used in placebo-controlled trials for assessing the presence/absence of lesions in the SIJ according to SIJ quadrants and halves on consecutive semicoronal slices through the joint.<sup>10,11</sup> These scores have also been used to determine operational cutoffs that define what constitutes a positive MRI for active or structural lesions typical of axSpA according to the number of SIJ quadrants.<sup>12,13,14</sup> These cut-offs may be different for the axial phenotype of PsA. For the spine, the Canada-Denmark assessment system documents the presence/absence of inflammatory and structural lesions in all regions of the spine according to anatomical location.<sup>15,16</sup> In addition, it scores for inflammation in the total spine and various subscores, such as the vertebral body corners, the facet joints, and the posterolateral elements.<sup>17,18</sup> It has been shown to be responsive and to discriminate between active therapy and placebo in a randomized trial of axSpA.<sup>18</sup> Evaluation of the SIJ and spine using these scores can also be incorporated into whole-body MRI (WB-MRI) methods, thereby allowing assessment of both axial and peripheral lesions with 1 imaging method.<sup>19,20</sup> These methodologies should be used in randomized

controlled trials (RCTs) of the axial phenotype of PsA to assess the efficacy of new therapeutic agents and to ensure appropriate case ascertainment, since assessment of plain radiographs of the SIJ is unreliable even in expert hands.

#### MRI for Peripheral Inflammation and Structural Damage Evaluation

The Outcome Measures in Rheumatology (OMERACT) MRI in Arthritis Group has developed and validated the Psoriatic Arthritis Magnetic Resonance Image Scoring System (PsAMRIS) method for the hand and foot, which scores synovitis, edema, tenosynovitis, periarticular inflammation, erosion, and bone proliferation.<sup>21</sup> In a sample of patients with PsA from an RCT, the PsAMRIS method showed good reliability and, for the inflammatory components, good responsiveness.<sup>22</sup> More recently, this group has developed consensus-based standardized definitions for the scoring of arthritis and enthesitis using WB-MRI.<sup>23,24</sup> WB-MRI has been shown to detect subclinical inflammation in PsA at both joints and entheses.<sup>25,26</sup> In the OMERACT WB-MRI score for inflammation in peripheral joints and entheses (WIPE), 83 joints are scored 0–3 separately for synovitis and osteitis, and 33 entheses scored 0–3 separately

for soft tissue inflammation and osteitis.<sup>24</sup> Good levels of reliability can be achieved between trained readers for status scores and for change over time.<sup>24</sup> This encourages further testing and refinement in clinical trials.

Following a systematic literature search,<sup>27</sup> the OMERACT MRI in Arthritis Group also recently developed a Heel Enthesitis MRI Scoring System (HEMRIS), in which enthesal lesions at the Achilles and plantar fascia insertions are assessed by separate scoring of BME, retrocalcaneal bursitis (Achilles insertion only), intratendinous inflammation, and peritendinous inflammation, all scored 0–3.<sup>28</sup> High levels of reliability were achieved in a recent OMERACT scoring exercise. At the 2020 GRAPPA annual meeting, heel enthesitis cases were displayed and reviewed by the attendees. An atlas for the HEMRIS has now been published.<sup>29</sup>

Thus, in addition to the WIPE WB-MRI system, which allows overall assessment of enthesitis and arthritis in the extremities, more detailed MRI systems are available for assessing heels (HEMRIS), hands, and feet (PsAMRIS). In contrast, no detailed systems for assessment of inflammation in the hip and knee in PsA have yet been published. This would be highly relevant, as involvement of weight-bearing joints in PsA contributes greatly to functional impairment. Radiographic evaluation is only capable of detecting structural lesions once damage is extensive. MRI evaluation of BME and synovitis effusion may enhance the discriminatory capacity of WB-MRI tools developed for the scoring of total inflammatory burden in PsA. Moreover, BME in peripheral joints has been reported as predictor of erosive progression in PsA.<sup>30</sup> The Hip Inflammation MRI Scoring System (HIMRISS) and the Knee Inflammation MRI Scoring System (KIMRISS) scoring methods have been successfully applied in osteoarthritis (OA),<sup>31–38</sup> and these systems are promising methods for use also in PsA. Using HIMRISS, bone marrow lesions (BML) in the hip are scored using a single electronic overlay on a Web-based interface positioned over the femoral head and extending into the acetabulum on consecutive coronal slices through the hip joint (scoring range 0–100). It has been shown to have very good to excellent reliability for status scores and change in BML for patients with OA receiving glucocorticoid injections.<sup>24,32</sup> In KIMRISS, BML is scored using specific overlays for the femur, tibia, and patella on consecutive sagittal slices through the knee joint (scoring range 0–500). It has also been shown to have very good reliability for status scores and change in patients with knee OA followed for 1 year in the Osteoarthritis Initiative study and in a pilot evaluation of adalimumab for inflammatory knee OA.<sup>36</sup> Synovitis effusion is scored on consecutive slices of fluid-sensitive noncontrast-enhanced sequences, according to a grading scheme (0–2 for HIMRISS, 0–4 for KIMRISS). Both methods have been tested by the OMERACT MRI in Arthritis Group for scoring inflammation in hip and knee joints on WB-MRI scans of patients with PsA and data are to be published in proceedings of OMERACT 2020.

## Conclusion

A methodological framework based on WB-MRI is now in

place for the comprehensive evaluation of both inflammatory and structural lesions throughout the skeleton in PsA. This should be used in inception cohort studies of patients with PsO and/or PsA presenting with undiagnosed back pain and in RCTs of new therapeutics. This will permit greater precision and discrimination of new therapeutics targeting inflammation in PsA with decreased sample size requirements. Assessment of disease modification will also require these MRI-based methods, as radiography is increasingly nonfeasible because the degree of radiographic changes in the short time frame of current clinical trials is small.

## REFERENCES

1. Rudwaleit M, van der Heijde D, Landewé R, Listing J, Akkoc N, Brandt J, et al. The development of Assessment of SpondyloArthritis international Society classification criteria for axial spondyloarthritis (part II): validation and final selection. *Ann Rheum Dis* 2009;68:777-83.
2. van der Linden S, Valkenburg HA, Cats A. Evaluation of diagnostic criteria for ankylosing spondylitis. A proposal for modification of the New York criteria. *Arthritis Rheum* 1984;27:361-8.
3. Feld J, Chandran V, Haroon N, Inman RD, Gladman D. Axial disease in psoriatic arthritis and ankylosing spondylitis: a critical comparison. *Nat Rev Rheumatol* 2018;14:363-71.
4. Chandran V, Tolusso DC, Cook RJ, Gladman DD. Risk factors for axial inflammatory arthritis in patients with psoriatic arthritis. *J Rheumatol* 2010;37:809-15.
5. Coates LC, Kavanaugh A, Mease PJ, Soriano ER, Acosta-Felquer ML, Armstrong AW, et al. Group for Research and Assessment of Psoriasis and Psoriatic Arthritis 2015 treatment recommendations for psoriatic arthritis. *Arthritis Rheumatol* 2016;68:1060-71.
6. Felbo SK, Terslev L, Østergaard M. Imaging in peripheral and axial psoriatic arthritis: contributions to diagnosis, follow-up, prognosis and knowledge of pathogenesis. *Clin Exp Rheumatol* 2018;36 Suppl 114:24-34.
7. Helliwell PS, Hickling P, Wright V. Do the radiological changes of classic ankylosing spondylitis differ from the changes found in the spondylitis associated with inflammatory bowel disease, psoriasis, and reactive arthritis? *Ann Rheum Dis* 1998;57:135-40.
8. Williamson L, Dockerty JL, Dalbeth N, McNally E, Ostlere S, Wordsworth BP. Clinical assessment of sacroiliitis and HLA-B27 are poor predictors of sacroiliitis diagnosed by magnetic resonance imaging in psoriatic arthritis. *Rheumatology* 2004;43:85-8.
9. Maksymowych WP, Lambert RG, Østergaard M, Pedersen SJ, Machado PM, Weber U, et al. MRI lesions in the sacroiliac joints of patients with spondyloarthritis: an update of definitions and validation by the ASAS MRI working group. *Ann Rheum Dis* 2019;78:1550-8.
10. Maksymowych WP, Wichuk S, Chiowchanwisawakit P, Lambert RG, Pedersen SJ. Development and preliminary validation of the Spondyloarthritis Research Consortium of Canada magnetic resonance imaging sacroiliac joint structural score. *J Rheumatol* 2015;42:79-86.
11. Maksymowych WP, Inman RD, Salonen D, Dhillon SS, Williams M, Stone M, et al. Spondyloarthritis Research Consortium of Canada magnetic resonance imaging index for assessment of sacroiliac joint inflammation in ankylosing spondylitis. *Arthritis Rheum* 2005;53:703-9.
12. Maksymowych WP, Baraliakos X, Weber U, Machado PM, Pedersen SJ, Sieper J, et al. Preliminary definition of a positive MRI for active lesions in the sacroiliac joints typical of axial spondyloarthritis. *Arthritis Rheumatol* 2020;72 Suppl 10:Abstract 2019.

13. Maksymowych WP, Baraliakos X, Weber U, Machado PM, Pedersen SJ, Sieper J, et al. Preliminary definition of a positive MRI for structural lesions in the sacroiliac joints in axial spondyloarthritis. *Arthritis Rheumatol* 2020;72 Suppl 10:Abstract 2020.
14. Maksymowych WP, Eshed I, Machado P, Pedersen S, Weber U, de Hooge M, et al. Consensus definitions for MRI lesions in the spine of patients with axial spondyloarthritis: first analysis from the Assessments in SpondyloArthritis International Society Classification Cohort. *Arthritis Rheumatol* 2020;72 Suppl 10:1878.
15. Lambert RGW, Pedersen SJ, Maksymowych WP, Chiowchanwisawakit P, Østergaard M. Active inflammatory lesions detected by magnetic resonance imaging in the spine of patients with spondyloarthritis — definitions, assessment system and reference image set. *J Rheumatol* 2009;36 Suppl 84:3-17.
16. Østergaard M, Maksymowych WP, Pedersen SJ, Chiowchanwisawakit P, Lambert RGW. Structural lesions detected by magnetic resonance imaging in the spine of patients with spondyloarthritis - definitions, assessment system and reference image set. *Rheumatology* 2009;36 Suppl 84:18-34.
17. Krabbe S, Østergaard M, Pedersen SJ, Weber U, Krober G, Maksymowych WP, et al. Canada-Denmark MRI scoring system of the spine in patients with axial spondyloarthritis: updated definitions, scoring rules and inter-reader reliability in a multiple reader setting. *RMD Open* 2019;5:e001057.
18. Krabbe S, Sørensen IJ, Jensen B, Møller J, Balding L, Madsen OR, et al. Inflammatory and structural changes in vertebral bodies and posterior elements of the spine in axial spondyloarthritis: construct validity, responsiveness and discriminatory ability of the anatomy-based CANDEN scoring system in a randomised placebo-controlled trial. *RMD Open* 2018;4:e000624.
19. Krabbe S, Østergaard M, Eshed I, Sørensen IJ, Jensen B, Møller JM, et al. Whole-body magnetic resonance imaging in axial spondyloarthritis: reduction of sacroiliac, spinal, and enthesal inflammation in a placebo-controlled trial of adalimumab. *J Rheumatol* 2018;45:621-9.
20. Krabbe S, Eshed I, Sørensen IJ, Møller JM, Jensen B, Madsen OR, et al. Novel whole-body magnetic resonance imaging response and remission criteria document diminished inflammation during golimumab treatment in axial spondyloarthritis. *Rheumatology* 2020;59:3358-68.
21. Østergaard M, McQueen F, Wiell C, Bird P, Boyesen P, Ejbjerg B, et al. The OMERACT psoriatic arthritis magnetic resonance imaging scoring system (PsAMRIS): definitions of key pathologies, suggested MRI sequences, and preliminary scoring system for PsA hands. *J Rheumatol* 2009;36:1816-24.
22. Glinatsi D, Bird P, Gandjbakhch F, Mease P, Boyesen P, Peterfy CG, et al. Validation of the OMERACT Psoriatic Arthritis Magnetic Resonance Imaging Score (PsAMRIS) for the hand and foot in a randomized placebo-controlled trial. *J Rheumatol* 2015;42:2473-9.
23. Østergaard M, Eshed I, Althoff CE, Poggenborg RP, Diekhoff T, Krabbe S, et al. Whole-body magnetic resonance imaging in inflammatory arthritis: systematic literature review and first steps toward standardization and an OMERACT scoring system. *J Rheumatol* 2017;44:1699-705.
24. Krabbe S, Eshed I, Gandjbakhch F, Pedersen SJ, Bird P, Mathew AJ, et al. Development and validation of an OMERACT MRI Whole-Body Score for Inflammation in Peripheral Joints and Enteses in Inflammatory Arthritis (MRI-WIPE). *J Rheumatol* 2019;46:1215-21.
25. Poggenborg RP, Eshed I, Østergaard M, Sørensen IJ, Møller JM, Madsen OR, et al. Enthesitis in patients with psoriatic arthritis, axial spondyloarthritis and healthy subjects assessed by 'head-to-toe' whole-body MRI and clinical examination. *Ann Rheum Dis* 2015;74:823-9.
26. Poggenborg RP, Pedersen SJ, Eshed I, Sørensen IJ, Møller JM, Madsen OR, et al. Head-to-toe whole-body MRI in psoriatic arthritis, axial spondyloarthritis and healthy subjects: first steps towards global inflammation and damage scores of peripheral and axial joints. *Rheumatology* 2015;54:1039-49.
27. Mathew AJ, Krabbe S, Kirubakaran R, Barr AJ, Conaghan PG, Bird P, et al. Utility of magnetic resonance imaging in diagnosis and monitoring enthesitis in patients with spondyloarthritis: an OMERACT systematic literature review. *J Rheumatol* 2019;46:1207-14.
28. Mathew AJ, Krabbe S, Eshed I, Gandjbakhch F, Bird P, Pedersen SJ, et al. The OMERACT MRI in enthesitis initiative: definitions of key pathologies, suggested MRI sequences, and a novel heel enthesitis scoring system. *J Rheumatol* 2019;46:1232-38.
29. Mathew AJ, Krabbe S, Eshed I, Lambert RG, Laredo JD, Maksymowych WP, et al. Atlas of the OMERACT Heel Enthesitis MRI Scoring System (HEMRIS). *RMD Open* 2020;6:e001150.
30. Poggenborg RP, Wiell C, Boyesen C, Boonen A, Bird P, Pedersen SJ, et al. No overall damage progression despite persistent inflammation in adalimumab-treated psoriatic arthritis patients: results from an investigator-initiated 48-week comparative magnetic resonance imaging, computed tomography and radiography trial. *Rheumatology* 2014;53:746-56.
31. Jaremko JL, Lambert RGW, Zubler V, Weber U, Loeuille D, Roemer FW, et al. Methodologies for semiquantitative evaluation of hip osteoarthritis by magnetic resonance imaging: approaches based on the whole organ and focused on active lesions. *J Rheumatol* 2014;41:359-69.
32. Maksymowych WP, Cibere J, Loeuille D, Weber U, Zubler V, Roemer FW, et al. Preliminary validation of 2 magnetic resonance image scoring systems for osteoarthritis of the hip according to the OMERACT filter. *J Rheumatol* 2014;41:370-8.
33. Jaremko JL, Pitts M, Maksymowych WP, Lambert RG. Development of image overlay and knowledge transfer module technologies aimed at enhancing feasibility and external validation of magnetic resonance imaging-based scoring systems. *J Rheumatol* 2016;43:223-31.
34. Maksymowych WP, Pitts M, Budak MJ, Gracey D, Lambert RG, McDougall D, et al. Development and preliminary validation of a digital overlay-based learning module for semiquantitative evaluation of magnetic resonance imaging lesions in osteoarthritis of the hip. *J Rheumatol* 2016;43:232-8.
35. Jaremko JL, Azmat O, Lambert RG, Bird P, Haugen IK, Jans L, et al. Validation of a knowledge transfer tool for the knee inflammation MRI scoring system for bone marrow lesions according to the OMERACT filter: data from the Osteoarthritis Initiative. *J Rheumatol* 2017;44:1718-22.
36. Jaremko JL, Jeffery D, Buller M, Wichuk S, McDougall D, Lambert RG, et al. Preliminary validation of the Knee Inflammation MRI Scoring System (KIMRISS) for grading bone marrow lesions in osteoarthritis of the knee: data from the Osteoarthritis Initiative. *RMD Open* 2017;3:e000355.
37. Jaremko JL, Azmat O, Lambert RG, Bird P, Haugen IK, Jans L, et al. Validation of a knowledge transfer tool according to the OMERACT filter: does web-based real-time iterative calibration enhance the evaluation of bone marrow lesions in hip osteoarthritis? *J Rheumatol* 2017;44:1713-7.
38. Jaremko J, Lambert RG, Pedersen SJ, Weber U, Lindsay D, Al-Ani Z, et al. OMERACT Hip Inflammation Magnetic Resonance Imaging Scoring System (HIMRISS) assessment in longitudinal study. *J Rheumatol* 2019;46:1239-42.