

Pediatric Behçet's Disease and Thromboses

BRICE KRUPA, ROLANDO CIMAZ, SEZA OZEN, MICHEL FISCHBACH, PIERRE COCHAT,
and ISABELLE KONÉ-PAUT

ABSTRACT. Objective. To describe the characteristics of a group of pediatric patients with Behçet's disease (BD) who presented at least 1 episode of thrombosis during their disease course.

Methods. We made a retrospective chart review of the clinical, biological, and radiological data of children with BD who presented at least 1 episode of either arterial or venous thrombosis. Data were extracted from both an international pediatric Behçet cohort and files referred from 7 French centers.

Results. Twenty-one patients were included. Diagnosis of BD was based on the criteria of the International Study Group for BD. Main locations for thrombosis were the cerebral sinuses, in 11 patients (52.4%); and lower limbs, in 9 patients (40.9%). Recurrent episodes were observed in 4 patients (21%). Thrombophilia measurements were normal in 14 patients out of 21, while anticardiolipin antibodies were positive in 4 patients, and 2 out of 21 had protein C deficiency. One patient had lupus anticoagulant. All patients were treated with colchicine. Corticosteroids were also added for variable periods in 13 patients. Five patients out of 21 were treated with anticoagulants (heparin, then anti-vitamin K) and 3 with antiplatelets (acetylsalicylic acid).

Conclusion. Thromboses are a serious complication of BD and may occur early in the disease course. The presence of thrombophilic markers could increase the risk of thrombosis in BD, but the size of our population does not allow any conclusion. An international cohort (PED-BD) is currently in place and will allow study of such cases longitudinally, as well as assessment of the elements that correlate with an increased risk of thrombosis in children with BD. (First Release Nov 15 2010; J Rheumatol 2011;387–90; doi:10.3899/jrheum.100257)

Key Indexing Terms:

BEHÇET'S DISEASE

CHILDREN

THROMBOSIS

THROMBOPHILIA

Behçet's disease (BD) is a relapsing systemic vasculitis first described in 1937 by Hulusi Behçet, a Turkish dermatologist¹. The prevalence of the disease is highest in Japan and in Mediterranean countries. Its multifactorial etiology combines abnormalities of both the innate and the adaptive immunity, leading to dysregulation of various proinflammatory cytokines². At the genetic level, BD has been associated with the histocompatibility antigen HLA-B5101³. The involvement of microbial antigens in the disease remains a plausible hypothesis. The diagnosis relies on the clinical basis, and the classification established in 1990 by the

International Study Group for Behçet's Disease (ISBD) is still the most commonly used even if it is not validated in pediatric patients⁴. The classical triad of BD combines uveitis, oral and genital aphthosis, and numerous systemic events including vasculitis, which occurs in 10% of cases. Thromboses occur in 50% of cases and could be caused by the association of abnormal procoagulant and anticoagulant factors, as well as by endothelial injury^{5,6,7,8}.

In France, the overall prevalence of BD is about 7.1 per 100,000 inhabitants, with differences by ethnicity⁹. The epidemiology of pediatric BD is difficult to assess because of conflicting definitions, but the number of identified cases is increasing^{10,11,12}. Familial forms are more frequent in children. Embolism is very unusual. Arterial involvement occurs in 2% to 10% of cases. The symptoms of the disease described in children are the same as those in adults, and include severe thromboses¹³ in 6.6% to 38.4% of patients, according to some studies^{14,15,16,17}.

We therefore sought to describe the characteristics of thrombosis in pediatric BD, and to find a possible link with thrombophilia. In adults, the respective roles of antithrombin III, protein C and S deficiency^{18,19,20}, factor V Leiden mutation, and prothrombin mutation are controversial^{5,21}.

MATERIALS AND METHODS

We retrospectively analyzed clinical, biological, and radiological data of children diagnosed with BD between May 1, 1990, and January 1, 2009,

From the Service de Pédiatrie Générale, Hôpital d'Enfants, Dijon; Service de Pédiatrie, Hôpital Femme Mère Enfant, Bron; Service de Pédiatrie, Hôpital de Hautepierre, Strasbourg; Service de Pédiatrie Générale Hématologie et Rhumatologie Pédiatriques, Hôpital Bicêtre, Centre de Référence des Maladies Auto-inflammatoires, Bicêtre, France; and Department of Paediatrics, Hacettepe University, Ankara, Turkey.

B. Krupa, MD, Service de pédiatrie générale, Hôpital d'Enfants; R. Cimaz, MD, Service de Pédiatrie, Hôpital Femme Mère Enfant; S. Ozen, MD, Department of Paediatrics, Hacettepe University; M. Fischbach, MD, Service de Pédiatrie, Hôpital de Hautepierre; P. Cochat, MD, Service de Pédiatrie, Hôpital Femme Mère Enfant; I. Koné-Paut, MD, Service de Pédiatrie Générale Hématologie et Rhumatologie Pédiatriques, Hôpital Bicêtre, Centre de Référence des Maladies Auto-inflammatoires.

Address correspondence to Dr. I. Koné-Paut, Service de Pédiatrie Générale, Hématologie et Rhumatologie Pédiatrique, Hôpital Bicêtre, 78 rue Général Leclerc, 94270 Le Kremlin Bicêtre, France.

E-mail: isabelle.kone-paut@bct.ap-hop-paris.fr

Accepted for publication September 21, 2010.

and who had at least 1 episode of arterial or venous thrombosis. Diagnosis of BD was made according to the clinical criteria of the 1990 ISBD⁴. We therefore included patients with recurrent oral ulcerations (more than 3 episodes in 12 months) associated with 2 of the following signs: recurrent genital ulceration or scars, ocular lesions (uveitis or vasculitis), skin lesions (erythema nodosum, papulopustular lesion, or acneiform nodules), and positive pathergy test (redness between 24 and 48 hours after skin puncture by a 24-gauge needle). Moreover, patients had to fulfill these criteria before age 16 years. Data were extracted from an International PED-BD cohort²² for 7 patients: 2 from Bicêtre Hospital (France), 1 from Lausanne Hospital (Switzerland), and 4 from Ankara Hospital (Turkey). The other 14 patients were referred from 7 French centers (Hopital Necker Enfants Malades, Hôpital Trousseau, Hôpital Bicêtre, Hôpitaux de Lyon, Nantes, Marseille, and Strasbourg). We established a grid with age at diagnosis, age at disease onset and type of first symptoms, time to onset and type of thrombosis, results of thrombophilia tests (protein C or S deficiency, activated protein C resistance, antithrombin, factor V Leiden, prothrombin mutation, lupus anticoagulant, anticardiolipin, anti- β_2 -glycoprotein I), methylene tetrahydrofolate reductase gene mutation, and treatments given. Data were then analyzed for descriptive statistics. Informed consents and institutional review board approval were obtained.

RESULTS

Twenty-one patients were included in our study (18 male, 3 female) with a 6:1 male-female ratio. They came from a population of 237 children, including 100 children from the PED-BD cohort and 137 patients from the 7 French centers, with a male-female ratio close to 1.3:1. In our study, 10 patients (47.6%) were Europeans while 6 were Turkish. Median age at the diagnosis of BD was 9.2 years (range 6–15 yrs). Mean time between the first symptoms of BD and the first episode of thrombosis was 22.8 months (range 0–96 mo). BD was not yet diagnosed at the time of thrombosis in 14 patients (66.6%); thrombosis led to the diagnosis of BD in 12 of them; BD was diagnosed 1 month after and 6 months after in the last 2 patients. Only 7 patients were diagnosed before thrombosis. Mean time between first symptoms of BD and diagnosis was 17.6 months. The main locations were the cerebral sinus in 11 patients (52.4%; Table 1, Figure 1), including 1 with jugular extension; and the lower limbs in 9 patients (47.4%). One patient had thrombosis of

the central vein of retina and another had thrombosis of the vena cava with extension to the right atrium. We found only 1 case of arterial thrombosis of the central artery of retina (in the only patient who went on to develop thrombosis of the vena cava and the hepatic and mesenteric veins). Four patients experienced several episodes of thromboses (21% recurrence). The first recurrences were between 2 weeks and 1 year and affected the vena cava in 2 patients, the hepatic vein in 1, and the saphenous vein in 1. The initial symptoms of BD were oral or bipolar aphthosis in 20 patients, associated with paralysis of cranial nerve VI in 1; and thrombophlebitis in 1 patient out of the 21. The pathergy test was positive in 7 patients out of 18 in whom it was performed (38.9%). The disease course was complicated by short stature linked to treatments and delayed puberty in 3 patients, and arthritis in 2 patients. Two patients had aneurysms (1 of the aorta and the other of the mesenteric artery). One patient had persistent urinary disorders (dysuria). There was 1 death, a 13-year-old boy who, 4 years after diagnosis, died from complications of thrombosis of the mesenteric vein.

Treatment carried out after the first thrombosis episode consisted of colchicine in all patients and corticosteroids in 13 patients (61.9%). Six patients were treated with azathioprine (28.6%). One of these subsequently received cyclophosphamide and mycophenolate mofetil, another was treated with cyclosporine A. One patient received methotrexate. Five patients out of the 21 (23.8%) were treated with anticoagulants (heparin and subsequently warfarin) and 3 (14.3%) with antiplatelets (low-dose acetylsalicylic acid). Three cases of recurrent thromboses were observed (all with warfarin) among the 5 patients treated with anticoagulants (4 with warfarin and 1 with tinzaparin sodium).

Thrombophilia laboratory examinations revealed 1 patient with lupus anticoagulant, 4 with positive anticardiolipin antibodies (3 medium and 1 low titer; 19%), and 2 patients with partial protein C deficiency; no family history of thrombosis was present in any patient.

One patient had a heterozygous variant of *MTHFR*. One patient was heterozygous and another was homozygous for the M694V mutation of the *MEFV* gene (11.8% of 17 patients were carriers of the mutation).

DISCUSSION

In our study, the male-female ratio was 6:1, much higher than the ratio in the 237-patient cohort, which was close to those reported in literature^{9,10,12}. However, being male is associated with severe forms of BD^{23,24}. Ten patients (47.6%) were Western Europeans whereas 6 were Turkish. Given the recruitment of our patients, these results do not suggest the existence of ethnic groups at a higher risk for thrombosis in BD. In our population, 7 patients out of 18 (38.9%) had a positive pathergy test. This positivity rate is equivalent to the results obtained in adults, namely 37.8% in

Table 1. Distribution of thromboses in 21 patients.

Location	No. Patients (%)
Venous	
Cerebral	11 (52.4)
Lateral sinus	7 (33.3)
Longitudinal sinus	4 (19.1)
Vena cava	2 (9.5)
Sural	5 (23.8)
Iliofemoral	3 (14.3)
Saphenous	2 (9.5)
Central vein of the retina	1 (4.8)
Hepatic	1 (4.8)
Mesenteric	1 (4.8)
Jugular	1 (4.8)
Arterial	
Central retinal artery	1 (4.8)

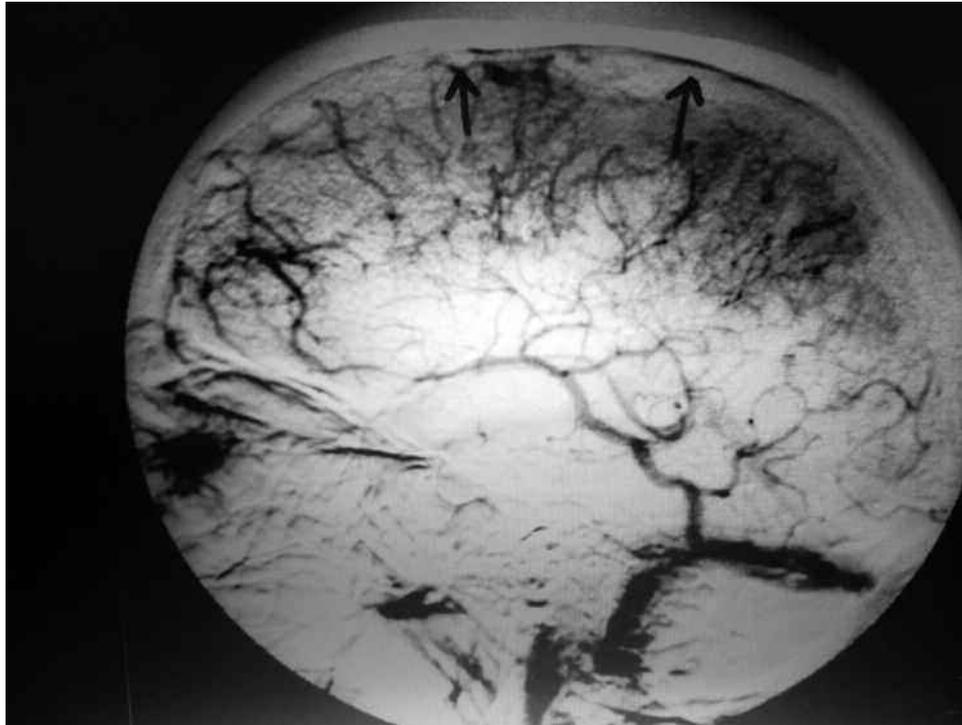

Figure 1. Sinus thrombosis on magnetic resonance angiogram. Arrows indicate the sinus thrombosis.

a cohort of 661 patients²⁵. Time to diagnosis of 17.6 months was close to that of the first occurrence of thrombosis of 22.8 months. This suggests a short time to treat patients before the onset of thrombotic complications. Incidentally, diagnosis was not made before first episode of thrombosis despite a long evolution of BD in 14 patients. The thromboses found in our study were venous (except for one of the central artery of retina) and occurred principally in large veins. The main location was the cerebral venous sinuses. In patients without BD, the principal location is the lower limbs.

A significant number of patients were treated with anticoagulants (23.8%) or antiplatelets (14.3%). Three of them had anticardiolipin antibodies, 1 had lupus anticoagulant, and 1 was immobilized because of sequelae of the first episode of thrombosis. This therapeutic approach, which is supported by some publications on cerebral thrombophlebitis²⁶, is challenged by other studies, which suggest that anticoagulants, in contrast to immunosuppressants, are ineffective in BD-related thromboses²⁷. Our study corroborates these data, because 3 patients out of 5 had other episodes of thrombosis despite anticoagulation. Only 1 study describes 7 cases of thromboses treated with anticoagulants with no relapses after more than 18 months, but it was associated with corticosteroids and either azathioprine or cyclophosphamide²⁸.

Anticardiolipin antibodies were found in 4 patients out of 21. This result does not suggest that the presence of these antibodies is a risk factor for thrombosis in BD, because they are common (40%) in adults with BD, whether they

have thrombosis or not²⁹. Two patients (9.5%) had moderate protein C deficiency. This rate is clearly higher than the proportion in the general population. Protein C deficiency is a known risk factor for thrombosis, but the small size of our population did not allow us to draw any conclusions^{30,31}.

Another interesting finding was identification of the M694V mutation of *MEFV* gene in 2 patients, one of whom was homozygous. Mutations of *MEFV* gene are known to be more frequent in BD (2.6% for M694V) than in the general European population^{32,33}. These studies implicate *MEFV* as a disease-modifying gene. Certain studies have even suggested that it is a risk factor for vasculitis and thrombosis in BD^{34,35}. Our results do not allow any conclusion because of the lack of systematic research and the small number of carriers in our population.

This is the largest cohort of children with BD-associated thrombosis. We found only a few case reports describing mostly cerebral venous thrombosis^{36,37} or other locations^{38,39}, and 1 cohort study of 7 patients²⁸.

Thromboses are a major clinical characteristic of BD, although they are not part of the international classification criteria. Our study suggests that both protein C deficiency and M694V mutation in the *MEFV* gene can be additional risk factors for thromboses in pediatric BD. However, we cannot conclude that, because of the lack of a comparison group, in addition to the small number of patients. Our study also highlights the long time to diagnosis in BD. Moreover, in 14 patients, diagnosis was made only after this serious complication had occurred. The great disparity of treatments

used in these patients shows the lack of consensus for therapy in children with BD-associated thromboses.

ACKNOWLEDGMENT

The authors thank Michael Hofer, CHUV Lausanne, Switzerland; Bénédicte Neven, Necker Enfants Malades Hospital, Paris; Guy Leverger, Armand Trousseau Hospital, Paris; Georges Picherot, Nantes Hospital, Nantes, France, for providing patients; and Isabelle Toutitou, CHU Montpellier, and Martha Darce, Bicêtre Hospital, for providing data.

REFERENCES

1. Behçet H. Über rezidivierende aphtöse durch ein virusverursachtes Geschwüre am Mund, am Auge, und an den Genitalien. *Dermatol Wochenschr* 1938;105:1152-7.
2. Gül A. Behçet's disease as an autoinflammatory disorder. *Curr Drug Targets Inflamm Allergy* 2005;4:81-3.
3. Yazici H, Tüzün Y, Pazarlı H, Yalçın B, Yurdakul S, Müftüoğlu A. The combined use of HLA-B5 and the pathergy test as diagnostic markers of Behçet's disease in Turkey. *J Rheumatol* 1980;7:206-10.
4. International Study Group for Behçet's Disease. Criteria for the diagnosis of Behçet's disease. *Lancet* 1990;335:1078-80.
5. Leiba M, Sidi Y, Gur H, Leiba A, Ehrenfeld M. Behçet's disease and thrombophilia. *Ann Rheum Dis* 2001;60:1081-5.
6. Ozdemir R, Barutcu I, Sezgin AT, Acikgoz N, Ermis N, Esen M, et al. Vascular endothelial function and plasma homocysteine levels in Behçet's disease. *Am J Cardiol* 2004;94:522-5.
7. Navarro S, Ricart JM, Medina P, Vaya A, Villa P, Todoli J, et al. Activated protein C levels in Behçet's disease and risk of venous thrombosis. *Br J Haematol* 2004;126:550-6.
8. Tunc SE, Aksu K, Keser G, Oksel F, Doganavsargil E, Pirildar T, et al. Platelet-activating factor and P-selectin activities in thrombotic and non-thrombotic Behçet's patients. *Rheumatol Int* 2005;25:326-31.
9. Mahr A, Belarbi L, Wechsler B, Jeanneret D, Dhote R, Fain O, et al. Population-based prevalence study of Behçet's disease: differences by ethnic origin and low variation by age at immigration. *Arthritis Rheum* 2008;58:3951-9.
10. Koné-Paut I, Gorchakoff-Molinias A, Weschler B, Toutitou I. Paediatric Behçet's disease in France. *Ann Rheum Dis* 2002;61:655-6.
11. Pivetti-Pezzi P, Accorinti M, Abdulaziz MA, La Cava M, Torella M, Riso D. Behçet's disease in children. *Jpn J Ophthalmol* 1995;39:309-14.
12. Koné-Paut I, Yurdakul S, Bahabri SA, Shafae N, Ozen S, Ozdogan H, et al. Clinical features of Behçet's disease in children: an international collaborative study of 86 cases. *J Pediatr* 1998;132:721-5.
13. Alper G, Yilmaz Y, Ekinci G, Köse Ö. Cerebral vein thrombosis in Behçet's disease: a case report. *Pediatr Neurol* 2001;25:332-5.
14. Koné-Paut I, Bernard JL. La maladie de Behçet chez l'enfant. *Arch Fr Pédiatr* 1993;50:145-54.
15. Koné-Paut I, Bernard JL. La maladie de Behçet chez l'enfant en France. *Arch Fr Pédiatr* 1993;50:561-5.
16. Laghmari M, Karim A, Allali F, Elmadani A, Ibrahim W, Hajjaj Hassouni N, et al. Childhood Behçet's disease: clinical and evolutive aspects. About 13 cases. *J Fr Ophtalmol* 2002;25:904-8.
17. Kim DK, Chang SN, Bang D, Lee ES, Lee S. Clinical analysis of 40 cases of childhood-onset Behçet's disease. *Pediatr Dermatol* 1994;11:95-101.
18. Demirel S, Sengul N, Yurdal MA, Tuzuner A, Ulus AT, Gurler A, et al. Haemostasis in patients with Behçet's disease. *Eur J Vasc Endovasc Surg* 2000;19:570-4.
19. Hampton KK, Chamberlain MA, Nenon DK. Coagulation and fibrinolytic activity in Behçet's disease. *Thromb Haemost* 1991;66:292-4.
20. Sengul N, Demirel S, Yurdal MA, Terzioglu G, Akin B, Gurler A, et al. Comparison of coagulation parameters for healthy subjects and Behçet disease patients with and without vascular involvement. *World J Surg* 2000;24:1584-8.
21. Oner AF, Gürgey A, Gürler A, Mesci L. Factor V Leiden mutation in patients with Behçet's disease. *J Rheumatol* 1998;25:496-8.
22. Koné-Paut I, Darce Billo M, Shahram F, Gattorno M, Cimaz R, Ozen S, et al. Pediatric Behçet's disease, PED-BD. An international study of 110 patients. One-year followup data. *Rheumatology* 2010;[in press].
23. El Menyawi MM, Raslan HM, Edrees A. Clinical features of Behçet's disease in Egypt. *Rheumatol Int* 2005;29:641-6.
24. Yazici H, Esen F. Mortality in Behçet's syndrome. *Clin Exp Rheumatol* 2008;26:138-40.
25. Alpsoy E, Dommez L, Onder M, Gunasti S, Usta A, Karincaoglu Y, et al. Clinical features and natural course of Behçet's disease in 661 cases: a multicentre study. *Br J Dermatol* 2007;157:901-6.
26. Saadoun D, Wechsler B, Resche-Rigon M, Trad S, Le Thi Huong D, Sbai A, et al. Cerebral venous thrombosis in Behçet's disease. *Arthritis Rheum* 2009;61:518-26.
27. Ahn JK, Lee YS, Jeon CH, Koh EM, Cha HS. Treatment of venous thrombosis associated with Behçet's disease: immunosuppressive therapy alone versus immunosuppressive therapy plus anticoagulation. *Clin Rheumatol* 2008;27:405-6.
28. Ozen S, Bilginer Y, Besbas N, Ayaz NA, Bakkaloglu A. Behçet disease: treatment of vascular involvement in children. *Eur J Pediatr* 2010;169:427-30.
29. Mader R, Ziv M, Adawi M, Mader R, Lavi I. Thrombophilic factors and their relation to thromboembolic and other clinical manifestations in Behçet's disease. *J Rheumatol* 1999;26:2404-8.
30. Goldenberg NA, Manco-Johnson MJ. Protein C deficiency. *Haemophilia* 2008;14:1214-21.
31. Albisetti M, Moeller A, Waldvogel K, Bernet-Buettiker V, Cannizzaro V, Anagnostopoulos A, et al. Congenital prothrombotic disorders in children with peripheral venous and arterial thromboses. *Acta Haematol* 2007;117:149-55.
32. Toutitou I, Magne X, Molinari N, Navarro A, Quellec AL, Picco P, et al. MEFV mutations in Behçet's disease. *Hum Mutat* 2000;16:271-2.
33. Imirzalioglu N, Dursun A, Tastan B, Soysal Y, Yalciner MC. MEFV gene is a probable susceptibility gene for Behçet's disease. *Scand J Rheumatol* 2005;34:56-8.
34. Rabinovich E, Shinar Y, Leiba M, Ehrenfeld M, Langevitz P, Livneh A. Common FMF alleles may predispose to development of Behçet's disease with increased risk for venous thrombosis. *Scand J Rheumatol* 2007;36:48-52.
35. Ataquanduz P, Erqun T, Direskeneli H. MEFV mutations are increased in Behçet's disease (BD) and are associated with vascular involvement. *Clin Exp Rheumatol* 2003;21:35-7.
36. Atkinson M, Moore E, Altinok D, Acsadi G. Cerebral infarct in paediatric neuro-Behçet's disease. *J Child Neurol* 2008;23:1331-5.
37. Budin C, Ranchin B, Glastre C, Fouilhoux A, Canterino I, David L. Neurologic signs revealing a Behçet's disease: two pediatric case reports. *Arch Pediatr* 2002;9:1160-2.
38. Seyahi E, Hamuryudan V, Hatemi G, Melikoglu M, Celik S, Fresko I, et al. Infliximab in the treatment of hepatic vein thrombosis (Budd-Chiari syndrome) in three patients with Behçet's syndrome. *Rheumatology* 2007;46:1213-4.
39. Besbas N, Ozyürek E, Balkanci F, Ozen S, Saatci I, Ozatlin F, et al. Behçet's disease with severe arterial involvement in a child. *Clin Rheumatol* 2002;21:176-9.