

# Treatment Response and Longterm Outcomes in Children with Chronic Nonbacterial Osteomyelitis

Anja Schnabel, Ursula Range, Gabriele Hahn, Reinhard Berner, and Christian M. Hedrich

**ABSTRACT.** *Objective.* The autoinflammatory bone disorder chronic nonbacterial osteomyelitis (CNO) covers a wide clinical spectrum, ranging from mild self-limited presentations to chronically active or recurrent courses, which are then referred to as chronic recurrent multifocal osteomyelitis (CRMO). Little is known about treatment options and longterm outcomes. We investigated treatment responses and outcomes in children with CNO.

*Methods.* A retrospective chart review was conducted in a tertiary referral center, covering 2004–2015. Disease activity was measured at 0, 3, 6, 12, and 24 months after treatment initiation, and at the last recorded visit.

*Results.* Fifty-six patients with CNO were identified; 44 had multifocal CNO. Fifty percent of patients relapsed after a median of 2.4 years, and as few as 40% remained relapse-free after 5 years. Nonsteroidal antiinflammatory drugs were used as first-line treatment in 55 patients, inducing remission after 3 months in all individuals with relapse rates of 50% after 2 years. Further treatment included corticosteroids ( $n = 23$ ), tumor necrosis factor- $\alpha$  (TNF- $\alpha$ ) inhibitors ( $n = 7$ ), and bisphosphonates ( $n = 8$ ). While 47% of patients with CNO relapsed within 1 year after corticosteroid therapy, favorable outcomes were achieved with TNF- $\alpha$  inhibitors or bisphosphonates (pamidronate).

*Conclusion.* CNO is a chronic disease with favorable outcomes within the first year, but high relapse rates in longterm followup. Particularly, patients with CRMO with long-lasting, uncontrolled inflammation were at risk for the development of arthritis. Our findings underscore the importance of a timely diagnosis and treatment initiation. Prospective studies are warranted to establish evidence-based diagnostic and therapeutic approaches to CNO. (J Rheumatol First Release May 1 2017; doi:10.3899/jrheum.161255)

## Key Indexing Terms:

OSTEOMYELITIS                      INFLAMMATION                      CRMO                      CNO  
NONBACTERIAL OSTEOMYELITIS                      TREATMENT

Chronic nonbacterial osteomyelitis (CNO) is an autoinflammatory bone disorder mostly affecting children and adolescents<sup>1,2,3,4</sup>. The clinical spectrum ranges from mild, self-limiting monofocal to prolonged, multifocal, recurrent courses, which are referred to as chronic recurrent multifocal

osteomyelitis (CRMO). Associations with other inflammatory conditions include palmoplantar pustulosis, psoriasis, and inflammatory bowel disease (IBD)<sup>4,5,6</sup>. Despite recent advances, we are only beginning to understand the pathophysiology of CNO. The expression of immune-regulatory cytokines interleukin (IL)-10 and IL-19 is altered in monocytes from patients with CNO, resulting in increased inflammasome activation and expression of proinflammatory cytokines IL-1 $\beta$ , IL-6, and tumor necrosis factor- $\alpha$  (TNF- $\alpha$ )<sup>4,5,7,8,9,10</sup>. Imbalanced expression of pro- and anti-inflammatory cytokines may promote inflammatory bone loss<sup>11,12,13</sup>.

Based on these observations, antiinflammatory treatment and/or osteoclast inhibition appear justified in CNO<sup>12</sup>. In the absence of placebo-controlled trials, treatment of CNO relies on personal experience, case collections, and expert opinion. Nonsteroidal antiinflammatory drugs (NSAID) are commonly used as first-line therapy. In patients who are refractory to NSAID or in individuals with vertebral lesions, more aggressive treatment is commonly applied, including corticosteroids, sulfasalazine (SSZ), methotrexate (MTX), bisphosphonates, or TNF- $\alpha$  inhibitors<sup>2,3</sup>.

Longterm outcomes are generally favorable in

From the Pediatric Rheumatology and Immunology Section, Department of Pediatrics, and Department of Radiology, and the Institute for Medical Informatics and Biometry, Universitätsklinikum Carl Gustav Carus, Technische Universität Dresden, Dresden, Germany.

A. Schnabel, MD, MSc, Pediatric Rheumatology and Immunology Section, Department of Pediatrics, Universitätsklinikum Carl Gustav Carus, Technische Universität Dresden; U. Range, PhD, Institute for Medical Informatics and Biometry, Universitätsklinikum Carl Gustav Carus, Technische Universität Dresden; G. Hahn, MD, Department of Radiology, Universitätsklinikum Carl Gustav Carus, Technische Universität Dresden; R. Berner, MD, PhD, Pediatric Rheumatology and Immunology Section, Department of Pediatrics, Universitätsklinikum Carl Gustav Carus, Technische Universität Dresden; C.M. Hedrich, MD, PhD, Pediatric Rheumatology and Immunology Section, Department of Pediatrics, Universitätsklinikum Carl Gustav Carus, Technische Universität Dresden.

Address correspondence to Drs. A. Schnabel or C.M. Hedrich, Pediatric Rheumatology and Immunology Section, Department of Pediatrics, Universitätsklinikum Carl Gustav Carus, Technische Universität Dresden, Fetscherstr. 74, 01307 Dresden, Germany.

E-mail: anja.schnabel@uniklinikum-dresden.de or christian.hedrich@uniklinikum-dresden.de

Accepted for publication March 14, 2017.

Personal non-commercial use only. The Journal of Rheumatology Copyright © 2017. All rights reserved.

CNO<sup>14,15,16,17</sup>. However, a subset of patients presents with vertebral fractures and/or chronically active or remittent disease with ongoing inflammation over years, and long-lasting, insufficiently controlled inflammation appears a risk factor for the development of arthritis<sup>18</sup>. Previous studies focused on disease outcomes independent of therapeutic regimens and/or used inconsistent evaluation periods that were mostly defined by the last medical visit (from 0.5–15 yrs)<sup>6,15,16,17</sup>. We investigated disease activity in children with CNO in response to treatment and demonstrate response to NSAID in the first year in a majority of patients, high relapse rates after prednisolone treatment, and long-lasting antiinflammatory effects of TNF- $\alpha$  inhibitors or bisphosphonates.

## MATERIALS AND METHODS

**Study design and patients.** We evaluated treatment responses in CNO at the Department of Pediatrics, University Medical Center Carl Gustav Carus, Dresden, Germany, a tertiary referral center. Fifty-six children were diagnosed with CNO between January 1, 2004, and December 31, 2015 (Table 1). Data were collected by reviewing electronic medical charts. The study was approved by the ethics committee of Technische Universität Dresden (EK 369102014).

In the absence of evaluated diagnostic tools, CNO was defined using the clinical score from Jansson, *et al*<sup>19</sup>, additional laboratory findings, bone biopsies, and magnetic resonance imaging (MRI) studies. Defining CNO by a score of  $\geq 39$  (“probable CNO”), sensitivity in our cohort was 71% and specificity 98%<sup>19</sup>. Defining CNO by a cutoff value of 29 (“uncertain diagnosis”), sensitivity was 89% and specificity 86%. For the control group, we used the 56 children with bacterial osteomyelitis published in Schnabel, *et al*’s study<sup>18</sup>.

**Outcome assessment.** The following datasets were collected: (1) clinical characteristics, including sex, age, local inflammatory signs, loss of function, fever ( $> 38.0^{\circ}\text{C}/100.4^{\circ}\text{F}$ ), number of painful sites, relapses, sequelae (hyperostosis, vertebral fractures, compression of blood vessels, or nerve involvement), extraosseous manifestation, and time of followup; (2) diagnostic tools: complete blood cell count (CBC), C-reactive protein (CRP), erythrocyte sedimentation rate (ESR), liver enzymes, lactate dehydrogenase, alkaline phosphatase, calcium, phosphate, ferritin, immunoglobulins, HLA-B27 status, microbiological cultures, bone biopsies, and findings on imaging (particularly MRI) at presentation and during followup; and (3) treatment: antibiotics, NSAID (ibuprofen, naproxen), corticosteroids, disease-modifying antirheumatic drugs (DMARD; MTX, SSZ), bisphosphonates (pamidronate), or TNF- $\alpha$  inhibitors [etanercept (ETN), adalimumab (ADA)]. Clinical outcomes were assessed at 0, 3, 6, 12, and 24 months after treatment initiation, and at the last visit.

Patients exclusively treated with NSAID were summarized in the NSAID treatment group. In the corticosteroid, bisphosphonate, and TNF- $\alpha$  inhibitor groups, concomitant use of NSAID was tolerated. Because we followed a “step-up strategy,” starting with NSAID and escalating treatment as needed, an individual patient may be included in the subgroup analysis a maximum of 4 times (e.g., NSAID failure and anti-TNF responder). Patients with spinal involvement were treated more aggressively. However, all patients with CNO with vertebral involvement concomitantly received NSAID. DMARD were applied in 2 patients, prednisolone in 7, TNF- $\alpha$  inhibitors in 6, and bisphosphonates in 6 (5/6 at diagnosis secondary to vertebral fractures).

Because no standardized outcome measures are available for CNO, we monitored clinical symptoms (pain, signs of inflammation) and objective measures (blood inflammation markers and number of lesions on imaging). MRI included (1) regional scans using native T1, contrast-enhanced T1 with fat saturation, and turbo-inversion-recovery-magnitude (TIRM) sequences, and (2) coronal whole-body MRI applying TIRM sequences. MRI scans

Table 1. Baseline characteristics of children with CNO (n = 56).

Variable	Value
<b>Demographic characteristics</b>	
Female/male, n	33/23
Age at symptom onset, yrs, median (range)	10.8 (3–17.2)
Age at diagnosis, yrs, median (range)	11.1 (3–17.9)
Delay in diagnosis, mos, median (range)	3.0 (0.02–60)
<b>Clinical characteristics</b>	
No. painful localizations per patient, median (range)	1 (1–7)
Local inflammatory signs, n (%) <sup>§</sup>	27 (48)
Loss of function, n (%) <sup>*</sup>	27 (48)
Fever, n (%) <sup>†</sup>	6 (11)
Arthritis, n (%)	20 (36)
Arthritis distant to CNO lesions, n (%)	7 (13)
Inflammatory bowel disease, n (%) <sup>‡</sup>	6 (11)
Palmoplantar pustulosis, n (%)	5 (9)
Sequelae, n (%) <sup>**</sup>	19 (34)
<b>Radiological characteristics in MRI</b>	
No. radiological lesions, median (range)	6 (1–16)
Unifocal manifestation, n (%)	13 (23)
<b>Inflammation markers, mean <math>\pm</math> SD</b>	
Leukocytes, 4.5–12.5 Gpt/l	8.2 $\pm$ 2.4
Thrombocytes, 150–400 Gpt/l	366 $\pm$ 99
Neutrophils, 43%–57%	52.4 $\pm$ 13.1
Lymphocytes, 30%–45%	33.0 $\pm$ 11.1
Monocytes, 0%–6%	8.1 $\pm$ 2.1
CRP, $> 5$ mg/l	16.9 $\pm$ 43
ESR, $> 15$ mm/h	31.7 $\pm$ 24.4
<b>Autoantibodies</b>	
HLA-B27–positive, n = 43, n (%)	9 (21)
ANA–positive, n = 34, n (%) <sup>***</sup>	5 (15)

<sup>§</sup> Presence of swelling, redness, and/or heat. <sup>\*</sup> Reduction in movement range of extremities and/or abnormal gait. <sup>†</sup> Temperature  $> 38.0^{\circ}\text{C}/100.4^{\circ}\text{F}$ . <sup>‡</sup> Crohn disease (n = 5), ulcerative colitis (n = 1). <sup>\*\*</sup> Hyperostosis, vertebral fracture, gibbus, compression of blood vessels, or nerve involvement. <sup>\*\*\*</sup> Two patients with low titer (1:80), 3 patients with high titer (1:320–1:2560). CNO: chronic nonbacterial osteomyelitis; CRP: C-reactive protein; ESR: erythrocyte sedimentation rate; ANA: antinuclear antibody.

were read by a pediatric radiologist experienced in bone imaging and inflammatory conditions (GH). Partial clinical remission was defined as overall subjective improvement and reduction of inflammatory variables, and full clinical remission by the absence of subjective and objective signs of inflammation. Relapse was defined as new onset of clinical symptoms and new lesions visible on MRI after temporary remission. Inefficacy was defined by the absence of improvement or disease progression resulting in treatment escalation.

**Statistical analysis.** Statistical analysis was performed using SPSS 21.0 software (SPSS Inc.). Kolmogorov-Smirnov tests were applied to test normal distribution of data. Categorical variables were reported as numbers (percent) and continuous variables as means  $\pm$  SD or median with ranges, depending on the presence of normal distribution. Kaplan-Meier survival curves indicate the probability of relapse-free survival and the median time to relapse (period from diagnosis to first relapse). Differences between groups were defined as statistically significant by 2-sided p values  $< 0.05$ .

## RESULTS

**Clinical characteristics.** Fifty-six children were diagnosed with CNO in our institution between 2004 and 2015. Patients’ characteristics are summarized in Table 1, some of which (49

patients) were included in a recent comparative analysis of CNO versus bacterial osteomyelitis<sup>18</sup>. Median age at disease onset was 11.1 years (Table 1), with a slight female predominance (1.4:1). Twenty-one children with CNO reported multifocal bone pain at disease onset, most commonly affecting lower extremities (41/56, 73%). A total of 26 patients (46%) presented CNO-related extraosseous symptoms, including arthritis (n = 20/56, 36%), IBD (n = 6/56, 11%), acne fulminans (n = 5/56, 9%), and palmoplantar pustulosis (n = 5/56, 9%). Seven children (13%) developed arthritis distant from CNO lesions a median of 4.9 years after disease onset (range 2.2–6.8 yrs), involving sacroiliac joints (n = 3), temporomandibular joints (n = 3), knees (n = 3), ankles (n = 2), hip (n = 1), and atlanto-occipital/-axial joints (n = 1). Patients affected by arthritis were characterized by delayed diagnosis (median 6.5 mos, range 3–60), relapsing multifocal courses (CRMO, mean  $13 \pm 4$  lesions), persistently active disease, and prolonged treatment (median 5.9 yrs, range 2.3–7.3). Two patients with CNO, whose families rejected antiinflammatory treatment, developed spondyloarthropathy after 6 years. One was a 14-year-old boy (HLA-B27–positive) with enthesitis-associated juvenile idiopathic arthritis. A 9-year-old girl (HLA-B27–negative) developed sacroiliitis, arthritis of the atlanto-axial and atlanto-occipital joints, and IBD (Crohn disease). HLA-B27 was positive in 9/43 tested patients (21%), 5 of whom developed arthritis.

Additional sequelae included spinal involvement in 25% (n = 14/56) with pathological vertebral fractures in 11% (n = 6/56), hyperostosis in 29% (n = 16/56; 4 with persistent mandibular swelling), compression of subclavian vein (n = 1/56), and femoral nerve involvement by paraosseous inflammation (n = 1/56).

**Pathological findings and patient stratification.** In analogy to the historic classification of bacterial osteomyelitis, we stratified distinct clinical presentations in our CNO cohort: (1) subacute presentations with symptoms of 2 weeks to 3 months (n = 12), (2) chronic presentations with symptoms of 3 months or longer (n = 40), and (3) relapsing, multifocal courses (CRMO; n = 29). In 4 patients, a definite classification to 1 distinct CNO subgroup was not possible.

At diagnosis, CBC was normal in 71% (n = 40/56), while 29% (n = 16/56) of patients with CNO had thrombocytosis. Monocytosis (7%–12%, normal range 1%–6%) was seen in 75% of the patients ( $8.1 \pm 2.1\%$ ); CRP ( $16.9 \pm 43$  mg/l) and/or ESR ( $31.7 \pm 24.4$  mm/h) were elevated in 52% (n = 29/56). The level of inflammatory markers (leukocytosis, CRP, ESR) did not correlate with clinical signs of inflammation, fever, or the number of osseous lesions on MRI. Clinical chemistry, including lactate dehydrogenase, liver enzymes, alkaline phosphatase, calcium, phosphate, immunoglobulin G (IgG), IgA, and IgM, was not significantly altered. Bone biopsies were available in 34/56 patients with CNO (61%), predominantly showing chronic inflammation with

lymphoplasmocytoid infiltrates in 27 patients with CNO (79%).

Coronal whole-body MRI studies (TIRM) were available in 42 patients, and regional MRI (native T1, contrast-enhanced T1 with fat saturation, and TIRM sequences) of the most affected area in 13/56 patients with CNO. Forty-four children (79%) developed multifocal bone involvement during followup, while only 12 patients (21%) exhibited monofocal disease. A total of 385 bone lesions were detected, the majority of which were located in the lower extremities (216, 56%). Of the 14 children presenting with vertebral involvement at time of diagnosis, 4 patients exhibited active lesions on MRI (including contrast enhancement in T1 sequences with fat saturation on regional scans, or hyper-intense lesions in TIRM sequences in regional or coronal whole-body MRI) 1 year after diagnosis.

**Disease course and treatment response.** Except for 1 individual with concomitant Crohn disease, all patients with CNO initially received NSAID. Twenty-three patients were treated with prednisolone, 6 with DMARD (2 MTX, 4 SSZ), 7 with TNF- $\alpha$  inhibitors (6 ETN, 1 ADA), and 8 with bisphosphonates (pamidronate). Treatment responses of 56 patients with CNO are provided in Figure 1. Patients with CNO were followed for a median of 2.4 years (range 0.3–9 yrs); of them, 21 were followed for more than 5 years. During followup, 33 patients developed a median of 1 relapse (range 1–6). As determined in the Kaplan-Meier survival analysis, median time from diagnosis to first relapse was 29 months (range 5–103 mos; Figure 2). Most patients with CNO showed favorable courses within the first year with clinical remission in 62% (n = 35/56) and relapse-free survival in 85%, independent of therapy. However, after 5 years, 60% had experienced a minimum of 1 relapse (Figure 2).

**Antibiotics.** Twenty patients with CNO (36%) were initially treated with antibiotics for suspected bacterial osteomyelitis. However, the number of patients who received antibiotics in CNO significantly declined over time (1998–2007: 70% and 2008–2015: 18%,  $p = 0.001$ ). Median duration of intravenous antibiotic therapy was 2 weeks (range 0–5), followed by oral therapy of 12 weeks (range 3–248 weeks). The patient with 248 weeks of antibiotic therapy was treated for suspected skeletal tuberculosis in external institutions. Exclusive antibiotic treatment failed to be effective in all patients with CNO. After 6 months of antibiotic treatment, 12 patients were characterized as nonresponders and were diagnosed with CNO. Eight patients with CNO treated with antibiotics reached partial remission. However, all of 8 patients with CNO and antibiotic treatment received additional NSAID.

**NSAID.** Generally, NSAID (naproxen 10–15 mg/kg/day, or ibuprofen 30 mg/kg/day) were applied as first-line treatment for a median of 13 months (range 3–90). Forty-four of the 55 patients initially treated with NSAID did not receive concomitant antiinflammatory therapy. NSAID were beneficial in all patients, resulting in either partial (34/44,

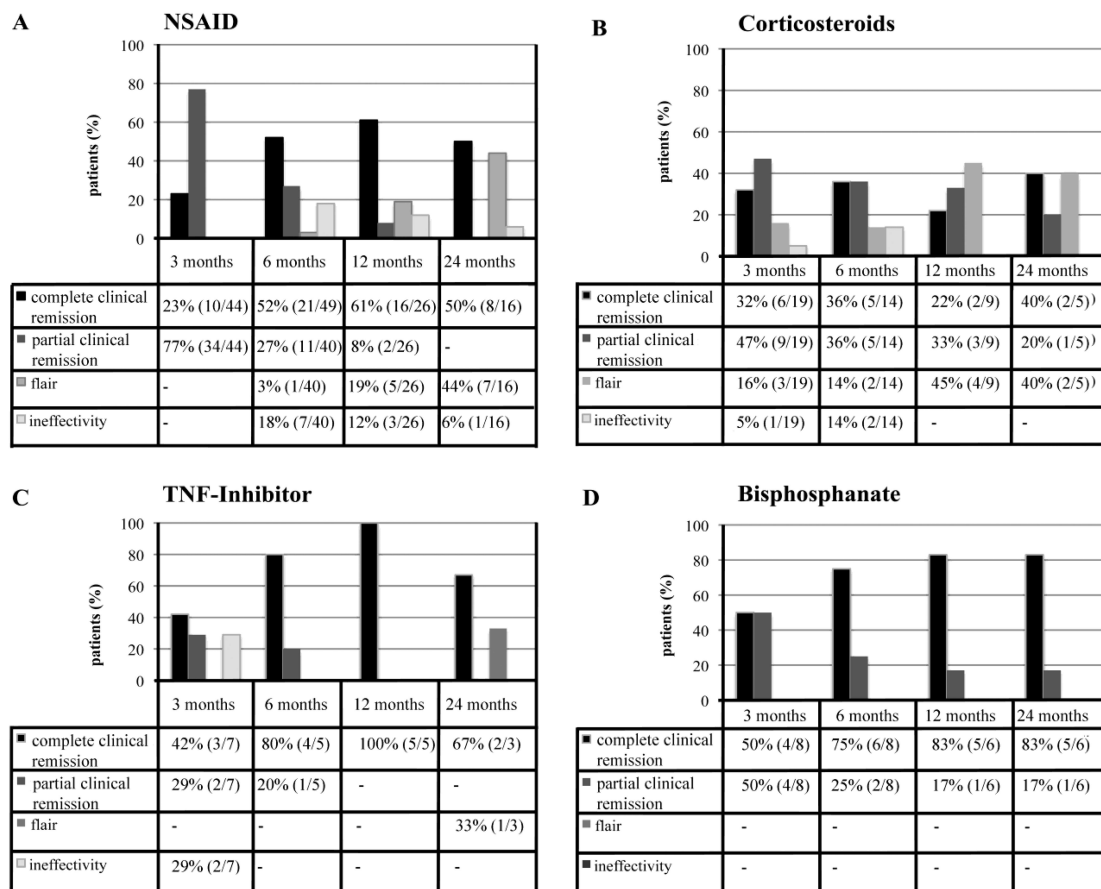

Figure 1. Clinical outcome after therapy with (A) NSAID, (B) steroids, (C) TNF- $\alpha$  inhibitor, and (D) bisphosphonates over a followup period of 3 to 24 months. NSAID: nonsteroidal antiinflammatory drugs; TNF- $\alpha$ : tumor necrosis factor- $\alpha$ .

77%) or complete remission (10/44, 23%) after 3 months (Figure 1). However, after 1 year 31% and after 2 years 50% of patients exhibited CNO-related symptoms or had relapsed (Figure 1). Patients unresponsive to NSAID treatment were characterized by a high proportion of jaw, clavicular, and vertebral involvement.

Whole-body MRI within the first year of NSAID treatment were available in 27 patients. In children with clinical remission, 18% exhibited new lesions (5/27), 56% had remaining activity (15/27), and 26% had complete "radiological remission" (7/27). Of note, none of the 5 patients who presented new lesions experienced clinical symptoms, and treatment was not escalated (because vertebral bodies were not affected).

**Corticosteroids.** In patients who failed to respond to NSAID, treatment was escalated, usually with oral prednisolone (2 mg/kg/day for 5–10 days, maximum 60 mg/day). All patients experienced clinical improvement after 2 weeks. However, 21% clinically relapsed or deteriorated after 3 months, and 45% after 1 year. After prednisolone therapy, MRI scans were available in 12 patients and presented no visible lesions in 3

patients (25%), remaining activity in 7 (58%), and new lesions in 2 (17%).

**DMARD.** Six children receiving DMARD were excluded from analyses: 4 were treated for accompanying arthritis and/or IBD, 1 was treated with SSZ and responded incompletely after 12 months, and 1 discontinued therapy after developing allergic exanthema.

**TNF- $\alpha$  inhibitors.** Patients who failed to improve under corticosteroid therapy were introduced to TNF- $\alpha$  inhibitors or bisphosphonates. All 7 patients who received TNF- $\alpha$  inhibitors were diagnosed with chronically active disease (CRMO with vertebral involvement in 5, associated arthritis in 4) and exhibited long-lasting disease activity prior to anti-TNF- $\alpha$  treatment (median 48 mos, range 1–65 mos). In all the children treated with TNF- $\alpha$  inhibitors, MRI were available within the first year. Anti-TNF therapy was effective in 5 patients. After 3 months, 2 patients reached partial and 3 patients reached complete remission. In all 5 patients, clinical remission remained stable after 12 months: 4/5 were free of visible lesions on MRI and 1/5 showed minimal activity. Anti-TNF treatment was ineffective in 2



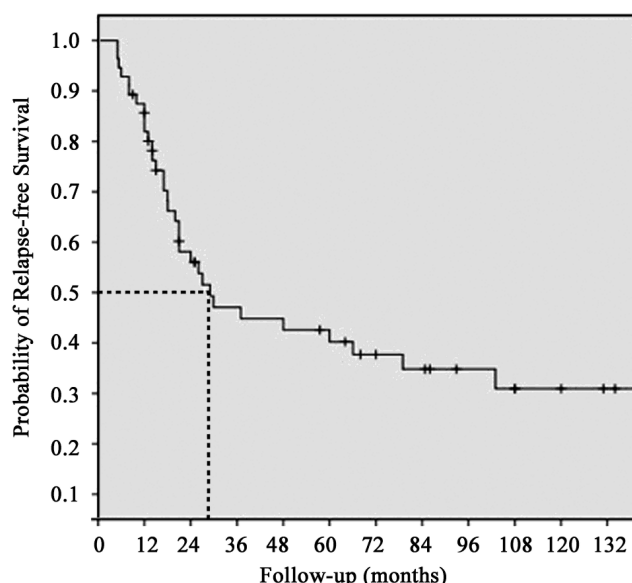

Figure 2. Probability of relapse-free survival in children with CNO, as determined by Kaplan-Meier analysis. Fifty-six children with CNO have been included, from which 33 children had a minimum of 1 relapse during followup. The dotted line indicates the median time from diagnosis to the first relapse (29 mos). CNO: chronic nonbacterial osteomyelitis.

patients, who failed to respond clinically and exhibited new lesions on MRI. Both individuals had developed side effects and discontinued treatment after 3 months (abdominal pain and reduced general condition). To some extent it remains unclear whether these patients reliably applied treatment before discontinuation.

**Bisphosphonates.** In our cohort, most favorable outcomes were achieved in patients who received pamidronate (Day 1: 0.5 mg/kg, days 2 and 3: 1 mg/kg, repeat after 3 and 6 mos with 1 mg/kg for 3 days;  $n = 8$ ). During the first cycle, 6 patients developed mild side effects, including fever ( $n = 4$ ), conjunctivitis ( $n = 2$ ), and mild hypocalcemia ( $n = 1$ ). After 6 months, 2/8 individuals reached partial and 6/8 complete remission. Followup data at 24 months were available for 6 patients; 5/6 had reached full and 1/6 had reached partial remission (Figure 1). Patients who received pamidronate were characterized by male sex (6/8, 71%), chronic multifocal disease (7/8, 86%), vertebral involvement with fractures (5/8, 63%), and long-lasting disease activity (median 48 mos). According to imaging techniques, best outcomes were seen in the bisphosphonates group. None of these children exhibited new lesions on MRI after 3 or 4 pamidronate cycles. Four symptom-free children (50%) showed no active lesions and 4 patients exhibited mild remaining activity on MRI.

## DISCUSSION

In the absence of randomized placebo-controlled trials, retrospective evaluation of clinical courses is the only available approach to understand treatment responses in CNO. We

assessed disease outcomes in response to treatment over a period of 2 years and at the end of followup. The reported cohort underwent standardized diagnostic and therapeutic procedures in a specialized tertiary referral center, largely eliminating a major limitation of retrospective studies. As discussed in previous reports, analysis was complicated by recurrent courses with phases of disease activity and inactivity, which may (in individual cases) be misinterpreted as therapeutic success<sup>4,10</sup>.

In agreement with other reports, the majority of patients presented with the severe phenotype CRMO and relapsed after a median of 29 months<sup>6,14</sup>. Of note, most previous reports evaluated disease outcomes at the last medical visit, which ranged between 0.5–15 years after diagnosis, resulting in variable remission rates<sup>6,15,16,17</sup>. While only 14% of patients with CNO in this cohort exhibited relapses within 1 year, as many as 60% were clinically active after 5 years. We conclude that longterm outcomes in children with CRMO may be less favorable than previously proposed<sup>15,16,17,20</sup> with ongoing disease activity and disease-related sequelae in 34%, particularly in children with long-lasting, uncontrolled inflammation<sup>18</sup> because of (1) delayed diagnosis, (2) insufficient treatment response, or (3) insufficient adherence, which increases the risk for arthritis. In agreement with other studies, CNO may evolve into spondyloarthropathy, which is supported by HLA-B27 positivity in 21% of the patients as compared with 8% in the general population<sup>15,21,22</sup>. Borzutzky, *et al* reported comparable rates of arthritis in a cohort of 70 patients with CNO (36% vs Borzutzky, *et al*'s 39%)<sup>23</sup>. Thus, our findings underscore the importance of a timely and correct diagnosis, followed by effective anti-inflammatory treatment for the prevention of longterm sequelae.

NSAID (ibuprofen and naproxen) are commonly used as first-line therapy in CNO without vertebral involvement and/or structural damage<sup>3,14,16</sup>. Indomethacin and meloxicam are not approved for children in Germany and therefore were not prescribed. Antiinflammatory effects of NSAID are achieved through cyclooxygenase inhibition and subsequently reduced prostaglandin production<sup>24</sup>. Further, variable effects of NSAID on the activity of inflammasomes have been reported<sup>25</sup>. Proinflammatory monocytes are centrally involved in the pathophysiology of CRMO, potentially contributing to osteoclast differentiation and activation<sup>2,8</sup>. Because prostaglandins are key mediators during osteoclast activation, and proinflammatory monocytes in CRMO are characterized by increased inflammasome activation<sup>7</sup>, the inhibition of cyclooxygenase and inflammasome activity appears to be a promising intervention in CNO<sup>2,3,4,8,12,26</sup>. Indeed, all patients with CNO treated with NSAID improved after 3 months. However, only 50% maintained stable clinical remission without further treatment at later timepoints. These observations agree with data from Kaiser, *et al* (57%)<sup>17</sup>. Of note, patients with CNO in Kaiser,

*et al*'s cohort exhibited comparable clinical (61% vs 51%) and "radiological remission" rates (26% vs 27%) after 12 months, when compared with the data of Beck, *et al*<sup>14</sup>.

In patients who did not reach remission under NSAID, treatment was escalated with corticosteroids. Like NSAID, corticosteroids reduce prostaglandin synthesis through the inhibition of phospholipase A2<sup>27,28</sup>. Further, corticosteroids inhibit nuclear factor- $\kappa$ B-mediated expression of proinflammatory cytokines (IL-1, IL-6, and TNF- $\alpha$ ), which are overexpressed in monocytes from patients with CRMO<sup>2,29</sup>. Corticosteroids induced short-term improvement in most patients (79%), two-thirds of whom relapsed or progressed within 12 months. Thus, we conclude that repeated oral courses are not beneficial. Corticosteroids may rather be used as bridging therapy during the establishment of DMARD treatment. To our knowledge, other studies did not investigate effects of corticosteroid effects alone, but did explore their potential as bridging agents until second-line DMARD reach effectiveness<sup>14,23</sup>.

Imbalanced expression of pro- and antiinflammatory cytokines is a hallmark of CNO<sup>3,8,26</sup>. Because TNF- $\alpha$  is a central contributor to systemic inflammation, activating various immune cells, TNF- $\alpha$  inhibitors appear to be a reasonable therapeutic option<sup>2,3,30,31,32,33,34</sup>. Several small case series document the induction of clinical and "radiological remission" to TNF- $\alpha$  inhibition in patients who are refractory to other therapy<sup>17,23,30,32,33</sup>. Here, 7 patients with CNO were treated with TNF- $\alpha$  inhibitors, all of whom were diagnosed with CRMO and had failed to respond to NSAID and/or corticosteroids. Further, patients with concomitant arthritis benefit from anti-TNF- $\alpha$  therapy. Seventy-one percent responded to TNF- $\alpha$  inhibitors after 3 months (Figure 1) and maintained remission after 12 months. Because of a lack of consistent treatment protocols, defined followup measures, and periods throughout the literature, treatment responses from previous studies are hardly comparable with our findings. Owing to the off-label character and high cost, biological therapy should be considered for severe CRMO refractory to other treatment<sup>32</sup>.

Here, the most promising longterm outcomes were achieved with pamidronate. Bisphosphonates were claimed to exert disease-modifying effects in patients with CNO through the inhibition of osteoclast-mediated bone resorption and the suppression of proinflammatory cytokines<sup>7,8,26,35</sup>. In concordance with previous reports, all patients treated with pamidronate reached clinical remission after 6 months, and remained stable after 2 years<sup>5,35,36,37</sup>. Patients treated with pamidronate were characterized by long-lasting disease activity, failure to respond to other medication, multifocal bone lesions, and/or spinal involvement. Though bisphosphonates are highly effective in controlling pain, remaining bone inflammation was detectable on MRI in 43% after 1 year, which agrees with previous reports<sup>36</sup>. Provided potential side effects, including growth retardation and the fact that bis-

phosphonates remain in the bone for years, bisphosphonates should be considered only in cases refractory to other treatment or in patients with primary vertebral involvement and structural damage<sup>38</sup>.

Future therapeutic approaches may target the imbalance between pro- and antiinflammatory cytokine expression. This may be achieved through (1) restoring molecular defects<sup>39</sup>, (2) blocking proinflammatory cytokines<sup>5,30,32</sup>, or (3) substituting antiinflammatory proteins<sup>40,41,42</sup>. Currently, restoring molecular defects is impossible, because the exact molecular defects resulting in CNO are incompletely understood. For blocking proinflammatory cytokines, studies unveiled increased IL-1 $\beta$  activation through inflammasomes in CRMO monocytes as compared with healthy controls<sup>7</sup>. Thus, blocking IL-1 $\beta$  may be a promising option in a subset of treatment-resistant patients with CRMO. In fact, patients with familial CNO (Majeed syndrome) and individual patients with sporadic CNO have been reported to respond to treatment with recombinant IL-1 receptor antagonist anakinra<sup>32,43,44</sup>. Provided that in addition to TNF- $\alpha$ , IL-6 is also increased in sera from patients with CRMO and that IL-1 $\beta$  increases not only TNF- $\alpha$  but also IL-6, blocking IL-6 or its receptors may be beneficial<sup>26</sup>. Finally, insufficiently expressed IL-10 could be delivered to monocytes to restore cytokine imbalance in CNO. However, systemic approaches hold the risk of side effects and targeted cell-specific applications, such as nanolipogels<sup>45</sup>, and are not established in the human system yet. Thus, future therapeutic approaches remain subject to speculation.

Standardized diagnostic and therapeutic approaches in our institution allowed a comprehensive retrospective analysis of treatment responses and longterm outcomes in patients with CNO. In most cases, CNO follows chronically active or remitting courses that require sufficient treatment. In individuals who are refractory to NSAID and/or corticosteroids, TNF- $\alpha$  inhibitors or bisphosphonates are safe and effective alternatives. Currently, consensus treatment plans and patient registries are about to start collecting prospective data on clinical, radiological, and serological (serum biomarkers) treatment responses. Randomized clinical trials comparing treatment effects of currently applied regimens are warranted to guarantee individually tailored, effective, and safe treatment options for patients with CNO.

## ACKNOWLEDGMENT

We thank Professor G. Fitze (Pediatric Surgery), Professor G. Lauer (Oral and Maxillofacial Surgery), and Dr. F. Thielemann (Orthopedic Surgery), and the Pediatric Rheumatology and Immunology Section, Universitätsklinikum Carl Gustav Carus, Technische Universität Dresden, Dresden, Germany.

## REFERENCES

1. Almeida de Jesus A, Goldbach-Mansky R. Monogenic autoinflammatory diseases: concept and clinical manifestations. *Clin Immunol* 2013;147:155-74.
2. Hedrich CM, Hahn G, Girschick HJ, Morbach H. A clinical and

- pathomechanistic profile of chronic nonbacterial osteomyelitis/chronic recurrent multifocal osteomyelitis and challenges facing the field. *Expert Rev Clin Immunol* 2013; 9:845-54.
3. Hedrich CM, Hofmann SR, Pablik J, Morbach H, Girschick HJ. Autoinflammatory bone disorders with special focus on chronic recurrent multifocal osteomyelitis (CRMO). *Pediatr Rheumatol Online J* 2013;11:47.
  4. Morbach H, Hedrich CM, Beer M, Girschick HJ. Autoinflammatory bone disorders. *Clin Immunol* 2013;147:185-96.
  5. Ferguson PJ, Sandu M. Current understanding of the pathogenesis and management of chronic recurrent multifocal osteomyelitis. *Curr Rheumatol Rep* 2012;14:130-41.
  6. Wipff J, Costantino F, Lemelle I, Pajot C, Duquesne A, Lorrot M, et al. A large national cohort of French patients with chronic recurrent multifocal osteitis. *Arthritis Rheumatol* 2015;67:1128-37.
  7. Hofmann SR, Kubasch AS, Ioannidis C, Rösen-Wolff A, Girschick HJ, Morbach H, et al. Altered expression of IL-10 family cytokines in monocytes from CRMO patients result in enhanced IL-1 $\beta$  expression and release. *Clin Immunol* 2015;161:300-7.
  8. Hofmann SR, Morbach H, Schwarz T, Rösen-Wolff A, Girschick HJ, Hedrich CM. Attenuated TLR4/MAPK signaling in monocytes from patients with CRMO results in impaired IL-10 expression. *Clin Immunol* 2012;145:69-76.
  9. Scianaro R, Insalaco A, Bracci Laudiero L, De Vito R, Pezzullo M, Teti A, et al. Deregulation of the IL-1 $\beta$  axis in chronic recurrent multifocal osteomyelitis. *Pediatr Rheumatol Online J* 2014;12:30.
  10. Sharma M, Ferguson PJ. Autoinflammatory bone disorders: update on immunologic abnormalities and clues about possible triggers. *Curr Opin Rheumatol* 2013;25:658-64.
  11. Cassel SL, Janczy JR, Bing X, Wilson SP, Olivier AK, Otero JE, et al. Inflammasome-independent IL-1 $\beta$  mediates autoinflammatory disease in Pstpip2-deficient mice. *Proc Natl Acad Sci U S A* 2014;111:1072-7.
  12. Hofmann SR, Schnabel A, Rösen-Wolff A, Morbach H, Girschick HJ, Hedrich CM. Chronic nonbacterial osteomyelitis: pathophysiological concepts and current treatment strategies. *J Rheumatol* 2016;43:1956-64.
  13. Lukens JR, Gross JM, Calabrese C, Iwakura Y, Lamkanfi M, Vogel P, et al. Critical role for inflammasome-independent IL-1 $\beta$  production in osteomyelitis. *Proc Natl Acad Sci U S A* 2014;111:1066-71.
  14. Beck C, Morbach H, Beer M, Stenzel M, Tappe D, Gattenlöhner S, et al. Chronic nonbacterial osteomyelitis in childhood: prospective follow-up during the first year of anti-inflammatory treatment. *Arthritis Res Ther* 2010;12:R74.
  15. Catalano-Pons C, Comte A, Wipff J, Quartier P, Faye A, Gendrel D, et al. Clinical outcome in children with chronic recurrent multifocal osteomyelitis. *Rheumatology* 2008;47:1397-9.
  16. Huber AM, Lam PY, Duffy CM, Yeung RS, Ditchfield M, Laxer D, et al. Chronic recurrent multifocal osteomyelitis: clinical outcomes after more than five years of follow-up. *J Pediatr* 2002;141:198-203.
  17. Kaiser D, Bolt I, Hofer M, Relly C, Berthet G, Bolz D, et al. Chronic nonbacterial osteomyelitis in children: a retrospective multicenter study. *Pediatr Rheumatol Online J* 2015;13:25.
  18. Schnabel A, Range U, Hahn G, Siepmann T, Berner R, Hedrich CM. Unexpectedly high incidences of chronic non-bacterial as compared to bacterial osteomyelitis in children. *Rheumatol Int* 2016; 36:1737-45.
  19. Jansson AF, Muller TH, Gliera L, Ankerst DP, Wintergerst U, Belohradsky BH, et al. Clinical score for nonbacterial osteitis in children and adults. *Arthritis Rheum* 2009;60:1152-9.
  20. Schultz C, Holterhus PM, Seidel A, Jonas S, Barthel M, Kruse K, et al. Chronic recurrent multifocal osteomyelitis in children. *Pediatr Infect Dis J* 1999;18:1008-13.
  21. Job-Deslandre C, Krebs S, Kahan A. Chronic recurrent multifocal osteomyelitis: five-year outcomes in 14 pediatric cases. *Joint Bone Spine* 2001;68:245-51.
  22. Vittecoq O, Said LA, Michot C, Mejjad O, Thomine JM, Mitrofanoff P, et al. Evolution of chronic recurrent multifocal osteitis toward spondylarthropathy over the long term. *Arthritis Rheum* 2000;43:109-19.
  23. Borzutzky A, Stern S, Reiff A, Zurakowski D, Steinberg EA, Dedeoglu F, et al. Pediatric chronic nonbacterial osteomyelitis. *Pediatrics* 2012;130:e1190-7.
  24. Kaspar D, Hedrich CM, Schmidt C, Liedert A, Claes LE, Ignatius AA. [Diclofenac inhibits proliferation and matrix formation of osteoblast cells]. [Article in German] *Unfallchirurg* 2005;108:18, 20-4.
  25. Daniels MJ, Rivers-Auty J, Schilling T, Spencer NG, Watremez W, Fasolino V, et al. Fenamate NSAIDs inhibit the NLRP3 inflammasome and protect against Alzheimer's disease in rodent models. *Nat Commun* 2016;7:12504.
  26. Hofmann SR, Schwarz T, Möller JC, Morbach H, Schnabel A, Rösen-Wolff A, et al. Chronic non-bacterial osteomyelitis is associated with impaired Sp1 signaling, reduced IL10 promoter phosphorylation, and reduced myeloid IL-10 expression. *Clin Immunol* 2011;141:317-27.
  27. Flower RJ, Blackwell GJ. Anti-inflammatory steroids induce biosynthesis of a phospholipase A2 inhibitor which prevents prostaglandin generation. *Nature* 1979;278:456-9.
  28. Hirayama T, Sabokbar A, Athanasou NA. Effect of corticosteroids on human osteoclast formation and activity. *J Endocrinol* 2002;175:155-63.
  29. Bruck N, Schnabel A, Hedrich CM. Current understanding of the pathophysiology of systemic juvenile idiopathic arthritis (sJIA) and target-directed therapeutic approaches. *Clin Immunol* 2015; 159:72-83.
  30. Batu ED, Ergen FB, Gulhan B, Topaloglu R, Aydingoz U, Ozen S. Etanercept treatment in five cases of refractory chronic recurrent multifocal osteomyelitis (CRMO). *Joint Bone Spine* 2015;82:471-3.
  31. Carpenter E, Jackson MA, Friesen CA, Scarbrough M, Roberts CC. Crohn's-associated chronic recurrent multifocal osteomyelitis responsive to infliximab. *J Pediatr* 2004;144:541-4.
  32. Eleftheriou D, Gerschman T, Sebire N, Woo P, Pilkington CA, Brogan PA. Biologic therapy in refractory chronic non-bacterial osteomyelitis of childhood. *Rheumatology* 2010;49:1505-12.
  33. Massara A, Cavazzini PL, Trotta F. In SAPHO syndrome anti-TNF-alpha therapy may induce persistent amelioration of osteoarticular complaints, but may exacerbate cutaneous manifestations. *Rheumatology* 2006;45:730-3.
  34. Walsh P, Manners PJ, Vercos J, Burgner D, Murray KJ. Chronic recurrent multifocal osteomyelitis in children: nine years' experience at a statewide tertiary paediatric rheumatology referral centre. *Rheumatology* 2015;54:1688-91.
  35. Miettinen PM, Wei X, Kaura D, Reslan WA, Aguirre AN, Kellner JD. Dramatic pain relief and resolution of bone inflammation following pamidronate in 9 pediatric patients with persistent chronic recurrent multifocal osteomyelitis (CRMO). *Pediatr Rheumatol Online J* 2009;7:2.
  36. Hofmann C, Wurm M, Schwarz T, Neubauer H, Beer M, Girschick H, et al. A standardized clinical and radiological follow-up of patients with chronic non-bacterial osteomyelitis treated with pamidronate. *Clin Exp Rheumatol* 2014;32:604-9.
  37. Roderick M, Shah R, Finn A, Ramanan AV. Efficacy of pamidronate therapy in children with chronic non-bacterial osteitis: disease activity assessment by whole body magnetic resonance imaging. *Rheumatology* 2014;53:1973-6.
  38. Hospach T, Langendoerfer M, von Kalle T, Maier J, Dannecker GE. Spinal involvement in chronic recurrent multifocal osteomyelitis

- (CRMO) in childhood and effect of pamidronate. *Eur J Pediatr* 2010;169:1105-11.
39. Sanchez GA, de Jesus AA, Goldbach-Mansky R. Monogenic autoinflammatory diseases: disorders of amplified danger sensing and cytokine dysregulation. *Rheum Dis Clin North Am* 2013;39:701-34.
  40. Aksentjevich I, Masters SL, Ferguson PJ, Dancey P, Frenkel J, van Royen-Kerkhoff A, et al. An autoinflammatory disease with deficiency of the interleukin-1-receptor antagonist. *N Engl J Med* 2009;360:2426-37.
  41. Jesus AA, Goldbach-Mansky R. IL-1 blockade in autoinflammatory syndromes. *Annu Rev Med* 2014;65:223-44.
  42. Stern SM, Ferguson PJ. Autoinflammatory bone diseases. *Rheum Dis Clin North Am* 2013;39:735-49.
  43. Pardeo M, Pires Marafon D, Insalaco A, Bracaglia C, Nicolai R, Messia V, et al. Anakinra in systemic juvenile idiopathic arthritis: a single-center experience. *J Rheumatol* 2015;42:1523-7.
  44. Herlin T, Fiirgaard B, Bjerre M, Kerndrup G, Hasle H, Bing X, et al. Efficacy of anti-IL-1 treatment in Majeed syndrome. *Ann Rheum Dis* 2013;72:410-3.
  45. Look M, Stern E, Wang QA, DiPlacido LD, Kashgarian M, Craft J, et al. Nanogel-based delivery of mycophenolic acid ameliorates systemic lupus erythematosus in mice. *J Clin Invest* 2013; 123:1741-9.