Near-infrared Fluorescence Optical Imaging in Early Rheumatoid Arthritis: A Comparison to Magnetic Resonance Imaging and Ultrasonography

Michaela Krohn, Sarah Ohrndorf, Stephanie G. Werner, Bernd Schicke, Gerd-Rüdiger Burmester, Bernd Hamm, Marina Backhaus, and Kay-Geert A. Hermann

ABSTRACT. Objective. Near-infrared fluorescence optical imaging (FOI) is a novel imaging technology in the detection and evaluation of different arthritides. FOI was validated in comparison to magnetic resonance imaging (MRI), greyscale ultrasonography (GSUS), and power Doppler ultrasonography (PDUS) in patients with early rheumatoid arthritis (RA).

Methods. Hands of 31 patients with early RA were examined by FOI, MRI, and US. In each modality, synovitis of the wrist, metacarpophalangeal joints (MCP) 2–5, and proximal interphalangeal joints (PIP) 2–5 were scored on a 4-point scale (0–3). Sensitivity and specificity of FOI were analyzed in comparison to MRI and US as reference methods, differentiating between 3 phases of FOI enhancement (P1–3). Intraclass correlation coefficients (ICC) were calculated to evaluate the agreement of FOI with MRI and US.

Results. A total of 279 joints (31 wrists, 124 MCP and 124 PIP joints) were evaluated. With MRI as the reference method, overall sensitivity/specificity of FOI was 0.81/0.00, 0.49/0.84, and 0.86/0.38 for wrist, MCP, and PIP joints, respectively. Under application of PDUS as reference, sensitivity was even higher, while specificity turned out to be low, except for MCP joints (0.88/0.15, 0.81/0.76, and 1.00/0.27, respectively). P2 appears to be the most sensitive FOI phase, while P1 showed the highest specificity. The best agreement of FOI was shown for PDUS, especially with regard to MCP and PIP joints (ICC of 0.57 and 0.53, respectively), while correlation with MRI was slightly lower.

Conclusion. FOI remains an interesting diagnostic tool for patients with early RA, although this study revealed limitations concerning the detection of synovitis. Further research is needed to evaluate its full diagnostic potential in rheumatic diseases. (J Rheumatol First Release May 1 2015; doi:10.3899/jrheum.141244)

Key Indexing Terms: FLUORESCENCE OPTICAL IMAGING MAGNETIC RESONANCE IMAGING

RHEUMATOID ARTHRITIS ULTRASONOGRAPHY

SENSITIVITY SPECIFICITY

Rheumatoid arthritis (RA) is a chronic inflammatory autoimmune disease leading to joint destruction and

From the Department of Radiology, and the Department of Rheumatology and Clinical Immunology, Charité University Hospital, Berlin; RHIO – Rheumatology, Immunology, Osteology Center, Düsseldorf; Berlin Cancer Center (Tumorzentrum Berlin), Berlin, Germany.

The Department of Rheumatology and Clinical Immunology, Charité University Hospital, Berlin, Germany, was supported by a research grant from Pfizer to perform the Xiralite imaging system examinations and analyses for this study. Dr. Hermann received lecture fees from Pfizer.

M. Krohn, MD, Department of Radiology, Charité University Hospital; S. Ohrndorf, MD, Department of Rheumatology and Clinical Immunology, Charité University Hospital; S.G. Werner, MD, RHIO; B. Schicke, Berlin Cancer Center (Tumorzentrum Berlin); G.R. Burmester, MD, PhD, Department of Rheumatology and Clinical Immunology, Charité University Hospital; B. Hamm, MD, PhD, Department of Radiology, Charité University Hospital; M. Backhaus, MD, PhD, Department of Rheumatology and Clinical Immunology, Charité University Hospital; K.G. Hermann, MD, PhD, Department of Radiology, Charité University Hospital

Address correspondence to Dr. K.G. Hermann, Charité University Hospital, Institute of Radiology, Charitéplatz 1, 10117 Berlin, Germany. E-mail: kghermann@gmail.com

Accepted for publication March 2, 2015.

deformity. Because of the low sensitivity of conventional radiography in the early phase of the disease, ultrasonography (US) and magnetic resonance imaging (MRI) are increasingly used to depict synovitis^{1,2,3,4}. US comprises the application of greyscale US (GSUS) and power Doppler mode US (PDUS). GSUS shows morphologic aspects such as synovial thickening, joint effusion, or erosive bony changes, while PDUS is used for the quantification of hypervascularization as a sign for active inflammation. MRI combines the depiction of morphologic aspects and vascularity and is considered the gold standard imaging modality in RA^{5,6}. For better patient comfort, the clinical application of low-field MR scanners with a magnetic field strength of < 1T was introduced, and studies have shown that sensitivity of low-field MRI is comparable to the usually performed high-field MRI^{5,7,8,9,10}.

In recent years, there was an increasing interest in optical imaging techniques focusing on the detection of active arthritis in animal models and humans^{11,12,13,14,15,16,17,18,19}. Near-infrared fluorescence optical imaging (FOI) with

nonspecific dyes, most commonly indocyanine green (ICG), has become a promising tool for the detection and monitoring of arthritides; it is less expensive than MRI and less time-consuming than both MRI and US^{13,14,15,20,21,22,23}. However, to date few data are available to support the wide use of FOI for routine diagnosis of early RA.

Our study aims to assess sensitivity and specificity of FOI in patients with early RA, using MRI and US as references, to evaluate its diagnostic potential in the clinical routine setting.

MATERIALS AND METHODS

Study design. Prior to the study, approval of the local ethics committee was obtained. Patients with early RA according to the American College of Rheumatology/European League Against Rheumatism classification criteria²⁴ were recruited between May 2013 and September 2013 and underwent MRI, US, and FOI within 2 weeks. Exclusion criteria were symptom duration of more than 12 months, therapeutic application of glucocorticoids, disease-modifying antirheumatic drugs (DMARD), or biologics; as well as skin lesions (small wounds, scratches, etc.). All patients gave written informed consent.

Near-infrared FOI. FOI was performed applying the Xiralite imaging system (Xiralite X4, Mivenion GmbH), following a standardized procedure as described 14,15 . Briefly, the patient's hands are placed on a preformed hand rest. After intravenous (IV) bolus administration of 0.1 mg/kg body weight ICG (ICG-Pulsion, PULSION Medical Systems SE), a dynamic image dataset of 360 pictures was acquired by an LED camera at a wavelength of 740 nm and a frequency of 1/s over a period of 6 min. FOI data were automatically reconstructed by the integrated software XiraView 3.6 (Figure 1). All FOI examinations were analyzed by an experienced rheumatologist (SGW). Wrist, metacarpophalangeal joints (MCP) 2–5, and proximal interphalangeal joints (PIP) 2–5 were semiquantitatively scored on a 4-point ordinate scale (0: no enhancement, 1: ≤ 25%, 2: 25–50%, 3: > 50%

enhancement of the affected joint area). Scores distinguished between 3 phases of enhancement: phase 1 (P1) includes all images until clearly increased signal intensities are visible in the fingertips; phase 2 (P2) comprises all images during increased signal intensities in the fingertips; phase 3 (P3) covers all images from the end of P2 until the end of the image stack ¹⁵. Additionally, PrimaVista mode (PVM), an automatically generated composite image of all FOI phases, was scored analogically.

MRI examinations. All MRI examinations were performed on a 0.31T MR scanner (O-scan, Esaote Biomedica). Patients were positioned on a chair in front of the MRI device with the clinically dominant hand placed in the permanent magnet using a dedicated dual phased-array hand coil. The imaging protocol was chosen in accordance with the guidelines of the RA study group of the Outcome Measures in Rheumatology Clinical Trials (OMERACT) initiative^{25,26,27}. The following sequences were acquired: coronal gradient-echo (GRE), short-tau inversion recovery, coronal T1-weighted spin-echo (SE), and coronal T1-weighted 3-D GRE sequences before and after IV bolus administration of 0.2 mmol/kg body weight Dotarem (Guerbet), a gadolinium-based contrast agent¹⁰. The examination procedure had an average duration of 30 min. The T1-weighted 3-D GRE datasets were used for the reconstruction of axial views. MR images were evaluated by a radiologist with 5 years of expertise in musculoskeletal imaging (MK). Synovitis of the wrist (distinguishing between distal radioulnar, radiocarpal, intercarpal, and carpometacarpal joints) and MCP joints 2-5 was scored semiquantitatively on a 4-point ordinate scale (0-3) according to the OMERACT-Rheumatoid Arthritis Magnetic Resonance Imaging Scoring (RAMRIS) criteria^{25,26}. PIP joints 2–5, which are not part of the RAMRIS, were scored in similar fashion as described⁷. For further analysis and comparability to FOI, all compartments of the wrist were summarized and transformed into a sum score.

US examinations. These examinations of the patients' clinically dominant hand were performed (Mylab 70 XVG) both in GSUS and PDUS. Wrist (radiocarpal, ulnocarpal, and midcarpal compartment), MCP joints 2–5, and PIP joints 2–5 were examined using both dorsal and palmar views. Synovitis of each joint was semiquantitatively evaluated with regard to synovial hypertrophy and effusion (GSUS) as well as to synovial hypervascularization

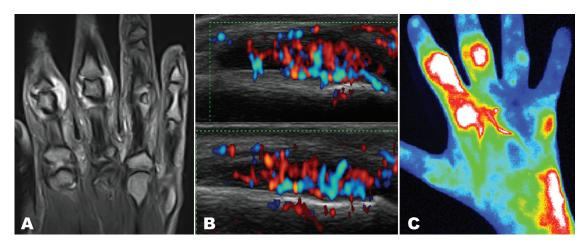

Figure 1. MRI, US, and fluorescence optical imaging in rheumatoid arthritis. A. T1-weighted 3-D gradient-echo sequence of the right hand after intravenous bolus application of a gadolinium-based contrast agent (Dotarem) in coronal orientation showing a thickened and strongly enhancing synovial membrane of the PIP joints II and III (corresponding to a synovitis score of 3 according to the OMERACT RAMRIS²⁶). B. PDUS of PIP joints II (upper) and III (lower), showing strong synovial hypervascularization in both joints. C. FOI hand examination, phase 1 (prior to increased signal intensities in the fingertips): Corresponding to the MRI and PDUS examinations, the right hand shows a strong indocyanine green enhancement in PIP joints II and III, but also in the MCP II and V as well as at the ulnar aspect of the wrist (corresponding pictures not shown for MRI and US examinations). MRI: magnetic resonance imaging; US: ultrasonography; OMERACT RAMRIS: Outcome Measures in Rheumatology Clinical Trials Rheumatoid Arthritis Magnetic Resonance Imaging Scoring; FOI: near-infrared fluorescence optical imaging; MCP: metacarpophalangeal joints; PDUS: power Doppler ultrasonography; PIP: proximal interphalangeal.

(PDUS) and scored on a 4-point (0–3) scale, as described ^{14,28}. Average duration of the examination was 20 min. All examinations were performed by a rheumatologist well-experienced in musculoskeletal ultrasonography (SO).

Statistical analysis. Sensitivity and specificity of the 3 FOI phases and PVM were analyzed in comparison to MRI as well as to US (GSUS and PDUS) because both are established diagnostic methods for the detection and evaluation of disease activity in RA within the clinical routine setting. Joints were regarded as positive when graded 1 or higher when applying the different imaging techniques. Agreement of FOI with MRI and US was assessed by calculation of ICC. ICC were interpreted as follows: ≤ 0.2 : poor; 0.3-0.4: fair; 0.5-0.6: moderate; 0.7-0.8: strong; and > 0.8: excellent agreement^{29,30}. Statistical analysis was performed by the statistical department of the Berlin Cancer Center (Tumorzentrum Berlin).

RESULTS

Descriptive statistics. Thirty-one patients (22 female; mean age 50.9 ± 13.3 yrs) with a mean disease duration of 5.6 ± 3.2 months (ranging from 1–11 mos) were enrolled. Demographic and clinical data of the study population are presented in Table 1. All patients underwent the FOI, MRI, and US examinations within 2 weeks (mean 3.3 ± 3.8 days; most patients received all examinations at the same day). Altogether, 279 joints (31 wrists, 124 MCP, and 124 PIP joints) were evaluated on MRI, US, and FOI. During this prospective study, no adverse events occurred and no missing data were imputed.

Comparison of FOI with MRI, GSUS, and PDUS. Sensitivity and specificity of each FOI phase (P1–3), PVM, and the overall FOI examination were calculated in comparison to MRI, GSUS, and PDUS. Additionally, ICC were calculated to evaluate the agreement of FOI with these reference methods.

FOI compared to MRI. Overall sensitivity/specificity of FOI compared to MRI was 0.81/0.00 (wrist), 0.49/0.84 (MCP), and 0.86/0.38 (PIP), respectively (Table 2). The intermediate phase (P2) turned out to be highly sensitive, especially with regard to the wrist (0.77) and PIP joints (0.85), while speci-

Table 1. Clinical and laboratory data of the study population (n = 31).

Characteristic	Mean (SD); range		
Age, yrs	50.94 (± 13.26); 26–75		
Disease duration, mos	$5.6 (\pm 3.24); 1-11$		
CRP, mg/dl	$2.28 (\pm 3.26); 0.13-11.6$		
ESR, mm/h	$30.14 (\pm 24.16); 4-80$		
RF, U/ml	49.57 (± 77.32); 1.3–259.8		
ACPA, U/ml	153.15 (± 301.17); 5.9–1135.1		
DAS28, 0-10	4.8 (± 1.31); 1.6–7.69		
Tender joint count	$7.78 (\pm 7.56); 1-25$		
Swollen joint count	4.95 (± 4.51); 1–19		
VAS patient, 0–100	61.91 (± 21.88); 20–95		
VAS physician, 0–100	51.82 (± 21.83); 20–90		
Morning stiffness, min	43.5 (± 75.99); 0–240		
•			

CRP: C-reactive protein; ESR: erythrocyte sedimentation rate; RF: rheumatoid factor (IgM); ACPA: anticitrullinated peptide antibodies; DAS28: 28-joint Disease Activity Score; VAS: visual analog scale.

ficity was weak (0.00 and 0.41, respectively). A markedly lower sensitivity was found for MCP joints (0.43) although corresponding specificity was higher (0.84). On the other hand, sensitivity was 0.69 and 0.54 for wrist and PIP joints, respectively, for P3, with a corresponding specificity of 0.00 and 0.82, respectively. P1 sensitivity was moderate in all joints (0.32–0.54), but specificity was high (0.96–1.00). PVM showed a sensitivity/specificity of 0.65/0.60 (wrist), 0.24/0.93 (MCP), and 0.58/0.74 (PIP).

The strongest agreement was found for PIP joints with an overall ICC of 0.50, with best correlations found for P2 (0.49) and PVM (0.51). Results regarding MCP joints were 0.48 (overall) and 0.45 (P2), followed by P1 with 0.38, while P3 and PVM were markedly lower compared to PIP joints (Table 3).

FOI compared to GSUS. Overall sensitivity/specificity of FOI compared to GSUS was 0.84/0.00 (wrist), 0.52/0.77 (MCP), and 0.82/0.23 (PIP), respectively; best sensitivities were found for P2 with 0.80 (wrist) and 0.82 (PIP), while specificity was low (0.00 and 0.27, respectively). Concerning MCP joints, P2 had a lower sensitivity (0.45), combined with a markedly higher specificity of 0.77 (Table 2). For P1, sensitivity was moderate (0.33–0.52), while specificity was high for all joints (0.75–0.88). PVM sensitivity/specificity was 0.64/0.50 (wrist), 0.27/0.91 (MCP), and 0.61/0.60 (PIP).

Overall agreement of FOI with GSUS was 0.34 and 0.33 for PIP and MCP joints, respectively (Table 3).

FOI compared to PDUS. Overall sensitivity/specificity of

Table 2. Sensitivity and specificity of fluorescence optical imaging (FOI) compared to magnetic resonance imaging (MRI), greyscale ultrasonography (GSUS), and power Doppler ultrasonography (PDUS) as reference methods.

Phase	M	MRI		GSUS		PDUS	
	Se	Sp	Se	Sp	Se	Sp	
Wrist							
All	0.81	0.00	0.84	0.00	0.88	0.15	
P1	0.54	1.00	0.52	0.75	0.63	0.69	
P2	0.77	0.00	0.80	0.00	0.81	0.15	
P3	0.69	0.00	0.68	0.00	0.63	0.15	
PVM	0.65	0.60	0.64	0.50	0.63	0.38	
MCP 2-5							
All	0.49	0.84	0.52	0.77	0.81	0.76	
P1	0.37	0.96	0.36	0.88	0.67	0.89	
P2	0.43	0.84	0.45	0.77	0.70	0.78	
P3	0.15	1.00	0.13	0.95	0.23	0.95	
PVM	0.24	0.93	0.27	0.91	0.41	0.89	
PIP 2–5							
All	0.86	0.38	0.82	0.23	1.00	0.27	
P1	0.32	0.97	0.33	0.85	0.69	0.88	
P2	0.85	0.41	0.82	0.27	1.00	0.29	
P3	0.54	0.82	0.42	0.52	0.69	0.63	
PVM	0.58	0.74	0.61	0.60	0.88	0.59	

All: overall value for FOI comprising all phases; P1: early phase; P2: intermediate phase; P3: late phase of enhancement; PVM: PrimaVista mode; MCP: metacarpophalangeal joints; PIP: proximal interphalangeal joints; Se: sensitivity; Sp: specificity.

Table 3. Agreement of fluorescence optical imaging (FOI) with magnetic resonance imaging (MRI) and ultrasonography shown by intraclass correlation coefficients (ICC).

ICC	Phase	MRI	GSUS	PDUS
Wrist				
	All	-0.063	-0.024	0.361
	P1	0.329	0.245	0.532
	P2	-0.097	-0.075	0.318
	P3	-0.340	-0.385	-0.159
	PVM	0.081	-0.012	0.131
MCP 2-5	5			
	All	0.475	0.333	0.568
	P1	0.375	0.294	0.660
	P2	0.445	0.287	0.538
	P3	0.217	0.120	0.437
	PVM	0.264	0.173	0.370
PIP 2-5				
	All	0.500	0.343	0.534
	P1	0.443	0.335	0.661
	P2	0.485	0.306	0.513
	P3	0.447	0.202	0.425
	PVM	0.505	0.355	0.528

GSUS: greyscale mode in ultrasonography; PDUS: power Doppler mode in ultrasonography; All: overall value for FOI comprising all phases; P1: early phase; P2: intermediate phase; P3: late phase of enhancement; PVM: PrimaVista mode; MCP: metacarpophalangeal joints; PIP: proximal interphalangeal joints.

FOI with PDUS as the reference method was 0.88/0.15 (wrist), 0.81/0.76 (MCP), and 1.00/0.27 (PIP). Best sensitivity was shown for P2 (0.70–1.00), with low corresponding specificity in PIP joints (0.29) and wrist (0.15); while for MCP joints, specificity of P2 was 0.78 (Table 2). P1 showed a lower sensitivity (0.63–0.69), whereas corresponding specificities were good to excellent (0.69–0.89). PVM sensitivity/ specificity was 0.63/0.38 (wrist), 0.41/0.89 (MCP), and 0.88/0.59 (PIP).

Overall ICC were 0.36 (wrist), 0.57 (MCP), and 0.53 (PIP), with best correlations shown for P1 with 0.53 (wrist), 0.66 (MCP), and 0.66 (PIP), while P2 resulted in lower ICC of 0.32, 0.54, and 0.51, respectively (Table 3).

DISCUSSION

Near-infrared FOI is a new imaging technology for diagnostic purposes and followup in rheumatic joint diseases. FOI with IV administration of nonspecific fluorophores, such as ICG, depicts disturbances of microvascularization of the examined area. Under inflammatory conditions, vascularization is usually increased compared to healthy tissues, because of highly dysregulated neovascularization 31,32. MRI and US are capable of depicting inflammatory thickening and hypervascularization of the synovial membrane in RA, which is suspected of leading to bone and joint destruction in the course of disease 17,32,33,34,35,36,37. In studies with animal models, FOI has shown to be an appropriate imaging method for the detection of arthritis 18,19; however, only a few *in vivo*

studies have been conducted in humans to evaluate FOI as a diagnostic approach in arthritides ^{11,13,14,15,17,22,23}. In all these studies, as in this present study, FOI was well tolerated and no adverse events were reported.

To our knowledge, our study is the first to analyze FOI with regard to different joint groups (PIP, MCP, and wrist joints) in comparison to both MRI and US in a cohort of early untreated patients with RA. Because both MRI and US are established imaging methods in early RA, in our study, sensitivity and specificity of FOI under definition of 3 different enhancement phases (P1–P3) were evaluated with MRI as well as GSUS and PDUS as reference examinations.

Highest sensitivity has been shown for P2, especially with regard to the wrist (0.77–0.81) and PIP joints (0.82–1.00), but with unsatisfactory corresponding specificity (0.00–0.41). Sensitivity of P1 and P3 were markedly lower; although their specificity was much higher compared to P2 (Table 2). These results correspond to the findings of 2 other studies that could show that P2 is the most sensitive phase and that P1 and P3 are attributed with higher specificities but lower sensitivities 14,15. Nevertheless, MCP joints constitute an exception in our study: P2 sensitivity (0.43-0.70) is lower than for wrist and PIP joints, but with remarkably higher corresponding specificity (0.77–0.84). Analogous findings have been found in prior studies. Meier, et al compared FOI joint-wise; however, they summarized the carpal joints and MCP joints as a subgroup and compared it to a subgroup consisting of PIP plus DIP joints¹³. Here, sensitivities and specificities were 0.35 and 0.93 for carpal/MCP joints and 0.60 and 0.85 for PIP/DIP joints, respectively. According to analyses by Schafer, et al, FOI is more sensitive with regard to the carpal and PIP joints compared to MCP joints²³; this is confirmed by the results of our study.

The automatically generated composite image (PVM) has shown variable results. PVM has formerly been evaluated in 2 studies showing strong agreement of PVM with MRI as well as clinical examination and moderate to good specificity values; however, sensitivity was moderate in both studies ^{14,15}.

Highest sensitivity values and good agreement rates were found when using PDUS as a reference method. These findings are concordant with the results of 1 study¹⁴ and reflect the fact that PDUS, like FOI (especially P1), primarily evaluates joint hypervascularization regardless of morphological aspects, which are also represented by ICC. GSUS, however, depicts morphological aspects only. As a consequence, correlation to FOI is weak. In contrast, MRI is able to show morphology, hypervascularization, and increased permeability of arterial vessel walls, leading to extravasation of the contrast agent into inflamed areas, while ICG half-life is too short (owing to extensive plasma protein binding and quick metabolization in the liver) to extravasate in sufficient amounts. Higher specificities of P3 (phase after increased signal intensities in the fingertips) indicate the depiction of a certain extravasation by FOI due to increased capillary

permeability, which has also been discussed by Werner, *et al*, who found best specificities and high agreement rates for P1 and P3¹⁵. This investigation is in part supported by the study of Fischer, *et al*, who reported about arthritic joints that partly show early enhancement and others showing late enhancement¹¹. Again, a study by Meier, *et al*²² highlighted the importance of early FOI uptake. Indeed, early enhancement of contrast agents is currently widely discussed as an important marker for synovial vascularity in the context of MRI studies^{38,39,40,41}. On the other hand, Schafer, *et al* found best results for intermediate (P2) and late enhancement (P3), applying dynamic raw data analysis, although their definition of phases substantially differs from this present study, because phases are defined by time only (P1: 0–120 s; P2: 120–240 s, P3: 240–360 s)²³.

Our study revealed high sensitivity scores of P2 (phase during increased signal intensities in the fingertips); however, these high scores combined with poor specificity and low correlation with MRI and US. This raises the question of whether the discriminatory power of this semiquantitative analysis is high enough to differentiate between physiological enhancement (like in the fingertips) and beginning hypervascularization. The occurrence of false-positive findings, especially in P2, has been discussed: Werner, et al reported normal FOI results in healthy control subjects of 95% to 98%^{14,15}. Thus, the authors conclude that the disagreement of FOI with MRI and US does not result from false-positive findings, but rather from "subclinical inflammation" not vet detectable by MRI and US^{14,15}. In a study by Fischer, et al, however, FOI was positive in 8 out of 70 joints in healthy volunteers $(11.4\%)^{11}$.

The dynamic analysis of FOI enhancement has shown to be advantageous with regard to a more standardized and objective image analysis ^{11,17,22,23}. Different approaches have been described so far: 3 studies performed a quantitative analysis of joint enhancement under consideration of the enhancement of the fingertips ^{11,17,23} and another study compared the rate of early enhancement and areas under the curve for both FOI and MRI, with good to excellent agreement rates also in comparison to the clinical examination²². These studies appear promising compared to the results of some studies that applied a semiquantitative analysis of FOI¹³.

Despite careful planning, this study has some limitations. The geometric arrangement of the camera and light-emitting diodes of the Xiralite system limit the depiction of inflammation at the palmar aspect of the hands. Fluorescence signals may be overlaid by fibrous or muscular structures and fatty tissue, for example with regard to MCP and wrist joints, resulting in a lower detection rate compared to other imaging methods. This is especially true if using cross-sectional imaging methods such as MRI and US, which allow for a more detailed anatomic resolution. Further, FOI unselectively depicts hypervascularized or inflamed areas, so that local

hypervascularity in skin lesions, such as small wounds or scratches, may overlay joint structures or even mimic synovitis and lead to false-positive findings because of its nature as a projection imaging technique. Therefore, as mentioned in the methods section, having these conditions was an exclusion criterion for our study. Other known confounders are tendinitis and tenosynovitis of extensor and flexor tendons. In our study, tenosynovitis was scored additionally on MR images as well as US; however, no significant differences were found under inclusion and exclusion of tenosynovitis into the statistical analysis. The method is further limited by ICG because of its high protein binding rate and quick metabolization in the liver^{13,17}. For better comparability with MRI, dyes with a lower binding rate and a longer half-life would be preferable, especially for better interpretability of the late phase.

Our study has shown variable results owing to 3 phases of FOI enhancement and different analytic aspects. As discussed, comparability to other studies is limited because different analytic approaches have been applied (quantitative vs semiquantitative assessment; variable arrangement of FOI phases; correlation of articular enhancement with enhancement in the fingertips, etc.), a practice that once more illustrates the lack in consistent standards for image analysis and grading of FOI. Further studies should apply clear patient cohorts and should comprise comparative dynamic analyses of MRI and FOI, if possible with histopathological correlation. Another interesting approach would be the analysis of sensitivity and specificity of FOI in combination with clinical and laboratory variables in comparison to MRI as gold standard, which might represent the diagnostic setting in the clinical routine. In addition, longitudinal studies, as performed by Meier, et al²², would allow for the evaluation of FOI with regard to clinical monitoring of patients with arthritis. However, most importantly, larger groups of healthy volunteers need to be examined to clarify the value of FOI for a reliable detection of arthritic joints.

Near-infrared FOI is a fast, nonionizing imaging modality with some potential for application in the diagnostic setting of rheumatic conditions, although this study showed an unreliable sensitivity and specificity of FOI compared to established imaging methods. Nevertheless, our results suggest that the phase-wise approach for a semiquantitative analysis of FOI is necessary and that phase 1 appears to be the most promising for the detection of arthritis although these results partly contradict prior studies. More studies are warranted to elucidate the value of FOI for reliable detection of inflammatory joint disease and for followup assessment of disease activity in patients with rheumatic disease, both in the clinical routine setting and in the context of clinical trials.

REFERENCES

 Backhaus M, Kamradt T, Sandrock D, Loreck D, Fritz J, Wolf KJ, et al. Arthritis of the finger joints: a comprehensive approach

- comparing conventional radiography, scintigraphy, ultrasound, and contrast-enhanced magnetic resonance imaging. Arthritis Rheum 1999;42:1232-45.
- Scheel AK, Hermann KG, Ohrndorf S, Werner C, Schirmer C, Detert J, et al. Prospective 7 year follow up imaging study comparing radiography, ultrasonography, and magnetic resonance imaging in rheumatoid arthritis finger joints. Ann Rheum Dis 2006;65:595-600.
- Hermann KG. [Magnetic resonance imaging of the hand in rheumatoid arthritis. New scientific insights and practical application]. [Article in German] Radiologe 2006;46:384-93.
- Vogel M, Kotter I, Henes J, Baumann M, Horger M. [MR imaging findings in rheumatoid arthritis - MRT of the hand in rheumatoid arthritis]. [Article in German] Rofo 2012;184:593-6.
- Ejbjerg BJ, Narvestad E, Jacobsen S, Thomsen HS, Ostergaard M.
 Optimised, low cost, low field dedicated extremity MRI is highly
 specific and sensitive for synovitis and bone erosions in rheumatoid
 arthritis wrist and finger joints: comparison with conventional high
 field MRI and radiography. Ann Rheum Dis 2005;64:1280-7.
- Ostergaard M, Szkudlarek M. Magnetic resonance imaging of soft tissue changes in rheumatoid arthritis wrist joints. Semin Musculoskelet Radiol 2001;5:257-74.
- Schirmer C, Scheel AK, Althoff CE, Schink T, Eshed I, Lembcke A, et al. Diagnostic quality and scoring of synovitis, tenosynovitis and erosions in low-field MRI of patients with rheumatoid arthritis: a comparison with conventional MRI. Ann Rheum Dis 2007;66:522-0
- Savnik A, Malmskov H, Thomsen HS, Bretlau T, Graff LB, Nielsen H, et al. MRI of the arthritic small joints: comparison of extremity MRI (0.2 T) vs high-field MRI (1.5 T). Eur Radiol 2001;11:1030-8.
- Eshed I, Althoff CE, Feist E, Minden K, Schink T, Hamm B, et al. Magnetic resonance imaging of hindfoot involvement in patients with spondyloarthritides: comparison of low-field and high-field strength units. Eur J Radiol 2008;65:140-7.
- Eshed I, Althoff CE, Schink T, Scheel AK, Schirmer C, Backhaus M, et al. Low-field MRI for assessing synovitis in patients with rheumatoid arthritis. Impact of Gd-DTPA dose on synovitis scoring. Scand J Rheumatol 2006;35:277-82.
- 11. Fischer T, Ebert B, Voigt J, Macdonald R, Schneider U, Thomas A, et al. Detection of rheumatoid arthritis using non-specific contrast enhanced fluorescence imaging. Acad Radiol 2010;17:375-81.
- Golovko D, Meier R, Rummeny E, Daldrup-Link H. Optical imaging of rheumatoid arthritis. Int J Clin Rheumatol 2011;6:67-75.
- Meier R, Thurmel K, Moog P, Noel PB, Ahari C, Sievert M, et al. Detection of synovitis in the hands of patients with rheumatologic disorders: diagnostic performance of optical imaging in comparison with magnetic resonance imaging. Arthritis Rheum 2012;64:2489-98.
- Werner SG, Langer HE, Ohrndorf S, Bahner M, Schott P, Schwenke C, et al. Inflammation assessment in patients with arthritis using a novel in vivo fluorescence optical imaging technology. Ann Rheum Dis 2012;71:504-10.
- Werner SG, Langer HE, Schott P, Bahner M, Schwenke C, Lind-Albrecht G, et al. Indocyanine green-enhanced fluorescence optical imaging in patients with early and very early arthritis: a comparative study with magnetic resonance imaging. Arthritis Rheum 2013;65:3036-44.
- Gompels LL, Lim NH, Vincent T, Paleolog EM. In vivo optical imaging in arthritis—an enlightening future? Rheumatology 2010;49:1436-46.
- Dziekan T, Weissbach C, Voigt J, Ebert B, Macdonald R, Bahner ML, et al. Detection of rheumatoid arthritis by evaluation of normalized variances of fluorescence time correlation functions. J Biomed Opt 2011;16:076015.
- Fischer T, Gemeinhardt I, Wagner S, Stieglitz DV, Schnorr J, Hermann KG, et al. Assessment of unspecific near-infrared dyes in

- laser-induced fluorescence imaging of experimental arthritis. Acad Radiol 2006;13:4-13.
- Meier R, Krug C, Golovko D, Boddington S, Piontek G, Rudelius M, et al. Indocyanine green-enhanced imaging of antigen-induced arthritis with an integrated optical imaging/radiography system. Arthritis Rheum 2010;62:2322-7.
- Ohrndorf S, Krohn M, Werner SG, Bahner M, Schirner M, Reiche BE, et al. Comparison of ICG-enhanced optical imaging to lowfield MRI and musculoskeletal ultrasound in patients with early rheumatoid arthritis. Ann Rheum Dis 2012;71 Suppl 3:712.
- Werner SG, Langer HE, Horneff G. Fluorescence optical imaging of juvenile arthritis. J Rheumatol 2011;38:1447.
- Meier R, Thuermel K, Noël PB, Moog P, Sievert M, Ahari C, et al. Synovitis in patients with early inflammatory arthritis monitored with quantitative analysis of dynamic contrast-enhanced optical imaging and MR imaging. Radiology 2014;270:176-85.
- Schafer VS, Hartung W, Hoffstetter P, Berger J, Stroszczynski C, Muller M, et al. Quantitative assessment of synovitis in patients with rheumatoid arthritis using fluorescence optical imaging. Arthritis Res Ther 2013;15:R124.
- Aletaha D, Neogi T, Silman AJ, Funovits J, Felson DT, Bingham CO 3rd, et al. 2010 rheumatoid arthritis classification criteria: an American College of Rheumatology/European League Against Rheumatism collaborative initiative. Ann Rheum Dis 2010; 69:1580-8.
- Ejbjerg B, McQueen F, Lassere M, Haavardsholm E, Conaghan P, O'Connor P, et al. The EULAR-OMERACT rheumatoid arthritis MRI reference image atlas: the wrist joint. Ann Rheum Dis 2005;64 Suppl 1:i23-47.
- Conaghan P, Bird P, Ejbjerg B, O'Connor P, Peterfy C, McQueen F, et al. The EULAR-OMERACT rheumatoid arthritis MRI reference image atlas: the metacarpophalangeal joints. Ann Rheum Dis 2005;64 Suppl 1:i11-21.
- Ostergaard M, Peterfy C, Conaghan P, McQueen F, Bird P, Ejbjerg B, et al. OMERACT Rheumatoid Arthritis Magnetic Resonance Imaging Studies. Core set of MRI acquisitions, joint pathology definitions, and the OMERACT RA-MRI scoring system. J Rheumatol 2003;30:1385-6.
- Scheel AK, Hermann KG, Kahler E, Pasewaldt D, Fritz J, Hamm B, et al. A novel ultrasonographic synovitis scoring system suitable for analyzing finger joint inflammation in rheumatoid arthritis. Arthritis Rheum 2005;52:733-43.
- Landis JR, Koch GG. The measurement of observer agreement for categorical data. Biometrics 1977;33:159-74.
- Shrout PE, Fleiss JL. Intraclass correlations: uses in assessing rater reliability. Psychol Bull 1979;86:420-8.
- Eisenblatter M, Holtke C, Persigehl T, Bremer C. Optical techniques for the molecular imaging of angiogenesis. Eur J Nucl Med Mol Imaging 2010;37 Suppl 1:S127-37.
- 32. Kennedy A, Ng CT, Biniecka M, Saber T, Taylor C, O'Sullivan J, et al. Angiogenesis and blood vessel stability in inflammatory arthritis. Arthritis Rheum 2010;62:711-21.
- Pap T, Distler O. Linking angiogenesis to bone destruction in arthritis. Arthritis Rheum 2005;52:1346-8.
- 34. Ostergaard M, Hansen M, Stoltenberg M, Gideon P, Klarlund M, Jensen KE, et al. Magnetic resonance imaging-determined synovial membrane volume as a marker of disease activity and a predictor of progressive joint destruction in the wrists of patients with rheumatoid arthritis. Arthritis Rheum 1999;42:918-29.
- 35. Szkudlarek M, Court-Payen M, Strandberg C, Klarlund M, Klausen T, Ostergaard M. Power Doppler ultrasonography for assessment of synovitis in the metacarpophalangeal joints of patients with rheumatoid arthritis: a comparison with dynamic magnetic resonance imaging. Arthritis Rheum 2001;44:2018-23.
- 36. Fukae J, Kon Y, Henmi M, Sakamoto F, Narita A, Shimizu M, et al.

- Change of synovial vascularity in a single finger joint assessed by power doppler sonography correlated with radiographic change in rheumatoid arthritis: comparative study of a novel quantitative score with a semiquantitative score. Arthritis Care Res 2010;62:657-63.
- 37. Walther M, Harms H, Krenn V, Radke S, Faehndrich TP, Gohlke F. Correlation of power Doppler sonography with vascularity of the synovial tissue of the knee joint in patients with osteoarthritis and rheumatoid arthritis. Arthritis Rheum 2001;44:331-8.
- 38. Hodgson R, Grainger A, O'Connor P, Barnes T, Connolly S, Moots R. Dynamic contrast enhanced MRI of bone marrow oedema in rheumatoid arthritis. Ann Rheum Dis 2008;67:270-2.
- Boesen M, Kubassova O, Bouert R, Axelsen MB, Ostergaard M, Cimmino MA, et al. Correlation between computer-aided dynamic gadolinium-enhanced MRI assessment of inflammation and

- semi-quantitative synovitis and bone marrow oedema scores of the wrist in patients with rheumatoid arthritis—a cohort study. Rheumatology 2012;51:134-43.
- Axelsen MB, Poggenborg RP, Stoltenberg M, Kubassova O, Boesen M, Horslev-Petersen K, et al. Reliability and responsiveness of dynamic contrast-enhanced magnetic resonance imaging in rheumatoid arthritis. Scand J Rheumatol 2013;42:115-22.
- Axelsen MB, Stoltenberg M, Poggenborg RP, Kubassova O, Boesen M, Bliddal H, et al. Dynamic gadolinium-enhanced magnetic resonance imaging allows accurate assessment of the synovial inflammatory activity in rheumatoid arthritis knee joints: a comparison with synovial histology. Scand J Rheumatol 2012;41:89-94.