

# Gout in the Axial Skeleton

RUKMINI M. KONATALAPALLI, PAUL J. DEMARCO, JAMES S. JELINEK, MARK MURPHEY, MICHAEL GIBSON, BRYAN JENNINGS, and ARTHUR WEINSTEIN

**ABSTRACT. Objective.** Gout typically affects the peripheral joints of the appendicular skeleton and rarely involves the axial joints. The literature on axial gout is limited to case reports and case series. This preliminary study was conducted to identify the frequency and characteristics of axial gout.

**Methods.** Six hundred thirty medical records with ICD codes 274.0, 274.82, and 274.9 for peripheral gout were reviewed. Ninety-two patients had clinical or crystal-proven gout, of which 64 had prior computed tomography (CT) images of the spine performed for various medical reasons. These CT images were reviewed for features of axial gout, which include vertebral erosions mainly at the discovertebral junction and the facet joints, deposits of tophi, and erosions in the vertebral body, epidural space, ligamentum flavum and pars interarticularis.

**Results.** Nine of the 64 patients had radiographic changes suggestive of axial gout. Lumbar vertebrae were most commonly involved, with facet joint erosions being the most common finding. Isolated involvement of the sacroiliac joints was seen in 2 patients. Axial gout had been diagnosed clinically in only one patient.

**Conclusion.** Radiologic changes of axial gout were more common than recognized clinically, with a frequency of 14%. Since not all patients had CT images, it is possible that the frequency of axial involvement was even greater. A prospective study is needed to further define this process. (J Rheumatol First Release Feb 1 2009; doi:10.3899/jrheum.080374)

*Key Indexing Terms:*

GOUT

SPINE

COMPUTED TOMOGRAPHY SCAN

Gout typically affects the peripheral joints of the appendicular skeleton, and has been reported to rarely involve the axial joints. The incidence of gout has increased greater than 2-fold over the last 2 decades and its prevalence in postmenopausal women approaches that of men<sup>1,2</sup>.

With this increase in the incidence and prevalence of gout, it is reasonable to assume that the prevalence of axial gout has also increased. However, much of the information on axial gout is limited to case reports or case series. In 69 case reports on axial gout, chronic tophaceous gout was

identified in 32 (46%)<sup>3-65</sup>. In these 69 patients, 34 (49%) had neck and/or back pain and 44 (63%) had elevated serum uric acid (SUA) concentrations. All levels of the axial skeleton were involved by gout, 33 (48%) involving the lumbar vertebrae, 20 (29%) the cervical vertebrae, 14 (20%) the thoracic vertebrae, and 6 (8.7%) the sacroiliac joints (SIJ). The presenting features of axial gout are reported to include neck stiffness<sup>3</sup>, back pain<sup>14,15</sup>, radiculopathy<sup>23,59</sup>, and severe neurologic compromise<sup>4,11,12</sup>. Axial gout can also occur without back pain<sup>5,6</sup>. SIJ gout can either be asymptomatic or present as acute sacroiliitis and/or as referred pain to the back, thigh, or hip<sup>8,66,67</sup>.

The pathology of gout involves urate deposition with resultant acute and chronic inflammation in the synovial fluid, articular cartilage, synovial membrane, and capsular and periarticular tissues<sup>68,69</sup>. The urate crystals penetrate into the subchondral bone, giving rise to erosions, cysts, and sclerotic appearance. In the SIJ large cystic erosions in the subchondral bone are considered to be more consistent with gout than irregularity and sclerosis of the joint margins<sup>70</sup>.

Plain radiographs and magnetic resonance imaging (MRI) have limited use in the identification of axial gout<sup>43,47,71,72</sup>. In all the case reports where MRI of the spine was performed, the diagnosis was not obvious and gout was confirmed by surgery<sup>29,36,42,44,51,60,65,72</sup>. On the other hand, CT imaging of the axial skeleton is the preferred modality to identify axial gouty changes. Tophaceous deposits containing calcium are well identified by CT scan and appear as

---

*From the Department of Rheumatology and Department of Radiology, Washington Hospital Center, Washington, DC, USA.*

*R.M. Konatalapalli, MD, Research Fellow/Rheumatology, Washington Hospital Center; P.J. DeMarco, MD, FACP, FACR, Clinical Associate Professor of Medicine, Georgetown University School of Medicine, Rheumatology, Washington Hospital Center; J.S. Jelinek, MD, FACR, Chair, Section of Radiology, Washington Hospital Center; M.D. Murphey, MD, Chief, Musculoskeletal Section, Department of Radiologic Pathology, Armed Forces Institute of Pathology, Washington, DC; B. Jennings, MD, Radiologist, Radiology Associates, Little Rock, Arkansas; M. Gibson, MD, Department of Radiology, National Navy Medical Center, Bethesda, Maryland, Assistant Professor of Radiology/Radiological Sciences, F. Edward Hébert School of Medicine, Uniformed Services University of the Health Sciences, Bethesda, Maryland; A. Weinstein, MD, FACP, FACR, Associate Chair, Department of Medicine, Director, Section of Rheumatology, Washington Hospital Center.*

*Address reprint requests to Dr. A. Weinstein, Section of Rheumatology, Georgetown University Medical Center, Washington Hospital Center, 110 Irving Street NW, Room 2A66, Washington, DC 20010.*

*E-mail: arthur.weinstein@medstar.net*

*Accepted for publication October 9, 2008.*

asymmetrical soft-tissue masses with surrounding density greater than that of a muscle<sup>34</sup>. Thus, in this retrospective clinical review, we chose to use CT imaging as the modality to identify the presence of axial gout.

## MATERIALS AND METHODS

**Patients.** A medical record review of patients with peripheral gout seen at Washington Hospital Center in the years 1998-2006 was performed. All records of patients with *International Classification of Diseases* (ICD-9) codes 274.0 (gouty arthritis), 274.82 (tophaceous gout), and 274.9 (gout unspecified) were reviewed. Patients were included in the study if they had crystal-proven gout documented in the record or had presumptive diagnosis of gout as determined by the rheumatology consultation service, which included characteristic history of gout attacks and review of peripheral radiographs with evidence of characteristic gouty erosions. Clinical and laboratory details of the selected patients were collected, including age, sex, ethnicity, hypertension, diabetes mellitus, renal insufficiency, diuretic and aspirin therapy, SUA level, and serum creatinine.

**Radiographic imaging.** Medical records were reviewed for the availability of CT images of neck/cervical region, chest/thoracic region, abdomen/lumbar region, or pelvis that were obtained for evaluation of a variety of clinical symptoms and body-cavity pathologies. Although the CT scans were obtained for various medical problems, none had been ordered to determine if axial gout was present.

The convention at our facility is to image C1-T2 for the CT neck, C6-L2 for CT chest, T9-L4 for CT abdomen, and L2-sacrum for pelvic views. Three radiologists initially reviewed these images individually, and later they also performed a second review together. The images were reviewed for changes suggestive of spinal gout in all the vertebrae and the SIJ, which include lobular juxtaarticular masses with an attenuation density greater than the surrounding muscle, and well defined intraarticular and juxtaarticular facet joint erosions with sclerotic borders and relative preservation of synovial joint spaces<sup>34</sup>.

## RESULTS

Six hundred thirty medical records with ICD codes of 274.0, 274.9, and 274.82 were reviewed. In 92 patients there was documented crystal-proven gout or attacks of gouty arthritis as determined by the rheumatology consultation service. Sixty-four of the 92 had CT images of cervical, thoracic, or pelvic region alone or in combination for axial pain or other medical conditions. Spinal gout was identified in 9 of these 64 patients (14%; Table 1). All were African American, which reflects our hospital's demographic population.

Seven patients (78%) had lumbar spine involvement and 3 (30%) thoracic spine involvement. None of the cervical spine images showed any changes suggestive of gout. Multiple vertebral levels were involved in 6 patients. Lumbar facet joint erosions were the most common finding (Table 1, Figure 1). The spinal processes were found to have tophi in one patient (Figure 2). Two patients had isolated SIJ changes, with tophi consistent with gout (Figure 3). Only 3 patients had back pain prompting CT scanning, and the images were interpreted as consistent with axial gout in only one.

Clinical and laboratory data of the 9 patients with evidence of spinal gout and 55 patients with no features of

Table 1. Radiographic changes suggestive of axial gout. All subjects were African American.

Sex	Age, yrs	Findings on Radiology
F	58	Sacroiliac joint (SIJ) erosions
M	64	L4-5 facet joint erosions
F	73	SIJ erosions, L3-4, L4-5 facet joint erosions
M	47	SIJ erosions
M	58	T12 pedicle, L2-3, L3-4 facet joints erosions
M	58	Multiple-level facet joint erosions L2-L5
M	61	Tophaceous deposit at L4-5. Facet joint erosions T11-L5. Tophi in multiple spinous processes of L2, L3, and L4
M	82	L2-3, L4-5, L5-S1 facet joint erosions
M	78	T12-L1, L3-4 facet joint erosions

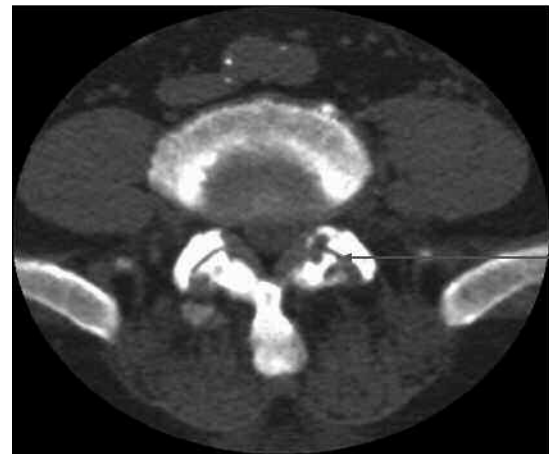

Figure 1. Erosive facet arthropathy associated with gouty arthritis.

spinal gout were compared (Table 2). We found no difference between groups in the age, SUA level, and other comorbid conditions. The mean SUA level in patients with spinal gout was 10.24 mg/dl as compared to the non-spinal gout patients at 8.36 mg/dl, which did not reach statistical significance. The results for all the vertebrae, imaged by level, are shown in Table 3. The vertebral levels with the most spinal gouty changes were L4 (12%) and L5 (9%).

## DISCUSSION

This was a study of a select population of patients with peripheral gouty arthritis who had axial CT scans available for analysis. A 14% frequency of suspected axial gout was identified. The demographic pattern showed a characteristic African American male predominance (78%). It is known that African Americans have higher incidence and prevalence of gout than Caucasians, mainly attributed to higher prevalence of hypertension and sickle cell anemia<sup>73,74</sup>. Although patients with axial gout had higher mean SUA concentrations than patients without axial gout, this was not statistically significant, but the sample size was small.

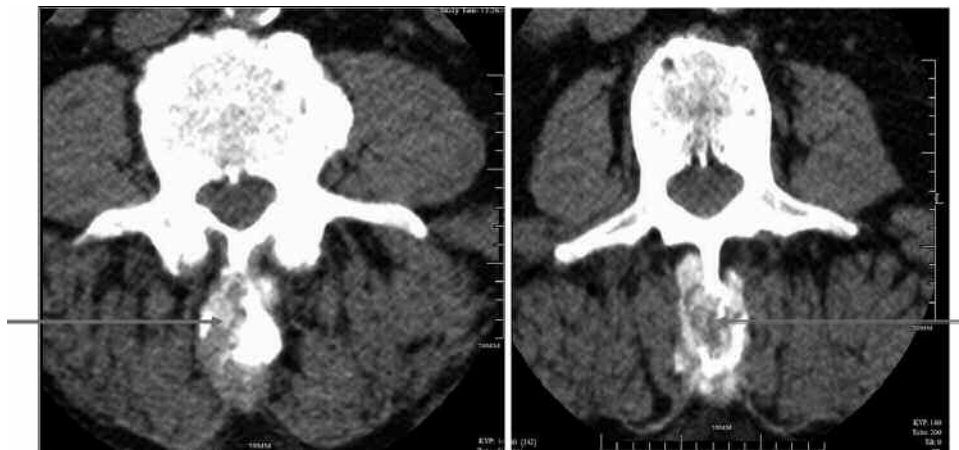

Figure 2. Spinous process with tophus: 2 views of the same patient.



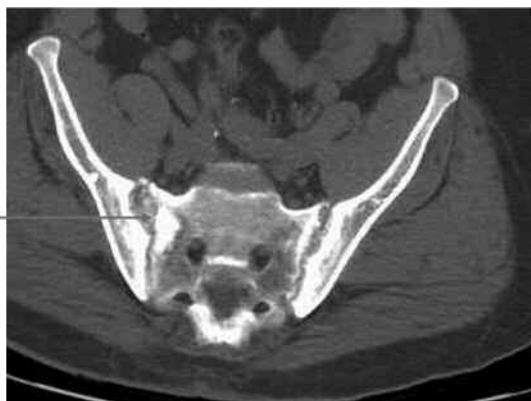

Figure 3. Tophus in a sacroiliac joint.

Table 2. Comparison of variables between spinal and non-spinal gout patients.

Variable	Spinal Gout, n = 9	Non-Spinal Gout, n = 55
Mean age, yrs	64.3	66.6
Mean serum urate, mg/dl	10.24	8.36
Diabetes mellitus, n (%)	3 (30)	25 (45)
Hypertension, n (%)	8 (89)	51 (92)
Renal insufficiency, n (%)	3 (30)	23 (42)
Endstage renal disease, n (%)	2 (22)	9 (16)
Diuretics, n (%)	5 (56)	27 (49)
Aspirin, n (%)	4 (44)	22 (40)

CT evidence for axial gout was more common in the lumbar spine (almost 80%) at the lower levels, i.e., L4 and L5. This is similar to cases in the literature, where 33 (approximately 45%) had lumbar vertebral involvement. However, many more of our 64 patients had lumbar CT scans than for the other spinal regions (Table 3). This predilection of spinal gout for the lumbar vertebrae is of

Table 3. Vertebral levels imaged in the CT scan.

Vertebral Level	No. of Vertebrae Imaged at Each Level	Axial Gout Changes (%)
C1-C5	6	0
C6-C7	33	0
T1-T2	34	0
T3-T8	28	0
T9-T11	84	T11 only: 1/84 (1)
T12	84	T12, L1: 2/84 (2)
L1	63	
L2	57	4/57 (7)
L3	84	6/84 (7)
L4	56	7/56 (13)
L5	56	5/56 (9)
SIJ	56	2/56 (4)

C: cervical, T: thoracic, L: lumbar, SIJ: sacroiliac joint.

interest. It may represent the previously observed phenomenon of monosodium urate deposition into sites of previous injury<sup>75</sup>.

None of the cervical spine images in our study revealed changes suggestive of gout, in contrast to the 20 cases of cervical spinal gout in the literature. However, our determination of cervical involvement was limited by the very small number of patients with cervical spine CT imaging. It is noteworthy that all 3 of our patients with SIJ abnormalities had renal insufficiency, but the presence of tophi in 2 supports the diagnosis of gout, rather than renal osteodystrophy.

Erosive changes in the spine can be seen in other arthritic and crystal deposition diseases such as rheumatoid arthritis, infectious arthritis, and calcium pyrophosphate dihydrate deposition disease. The distribution of the erosive changes in our series, which constituted multilevel contiguous and noncontiguous axial involvement, the absence of disc calcification, and the identification of axial tophi in the presence of peripheral gouty arthritis, makes other diagnoses less likely.

Important limitations of our study include the lack of his-

tologic confirmation (crystal identification) of axial gout, the subjects not studied prospectively by CT scanning and clinical and laboratory evaluations, the unequal distribution of the spinal levels that were imaged leading to the lack of adequate cervical and thoracic spinal radiographs studied compared to the lumbar spinal images, and the relatively small number of patients. The radiographs were not read in a blinded fashion and there were no controls. It should be noted that axial gout was identified with reasonable but not absolute certainty based only on the presence of clinical gout and characteristic CT features, but in the absence of histologic confirmation<sup>66,76</sup>.

In our study, only 3 of the 64 cases had symptoms of back pain that prompted the CT imaging, but axial gout was diagnosed clinically in only one. The remaining 8 cases were identified by us after the review of the available CT images. These results clearly suggest that the frequency of axial gout may be much higher than previously known, that it may occur in the absence of back pain, and that physicians are not aware of the potential existence of axial involvement in gout patients. Further, the diagnosis may be missed even when CT scanning is obtained. Prospective studies are needed to determine the actual prevalence of spinal gout, and whether clinical and laboratory features correlate with spinal involvement.

## REFERENCES

- Arromdee E, Michet CJ, Crowson CS, O'Fallon WM, Gabriel SE. Epidemiology of gout: is the incidence rising? *J Rheumatol* 2002;29:2403-6.
- Choi H. Epidemiology of crystal arthropathy [review]. *Rheum Dis Clin North Am* 2006;32:255-73.
- Kersley GD, Mandel L, Jeffrey MR. Gout; an unusual case with softening and subluxation of the first cervical vertebra and splenomegaly. *Ann Rheum Dis* 1950;9:282-04.
- Koskoff YD, Morris LE, Lubic LG. Paraplegia as a complication of gout. *JAMA* 1953;152:37-8.
- Levin MH, Lichtenstein L, Scott HW. Pathologic changes in gout; survey of eleven necropsied cases. *Am J Pathol* 1956;32:871-95.
- Hall MC, Selin G. Spinal involvement in gout. *J Bone Joint Surg Am* 1960;42:341-3.
- Lievre JA, Leroux-Robert J, Bacri J. An uncommon cervico-brachial painful condition. *Presse Med* 1961;69:1525-6.
- Malawista SE, Seegmiller JE, Hathaway BE, Sokoloff L. Sacroiliac gout. *JAMA* 1965;194:954-6.
- Lambeth JT, Burns-Cox CJ, MacLean R. Sacroiliac gout associated with hemoglobin E and hypersplenism. *Radiology* 1970;95:413-5.
- Vincent AL, Cockerill EM. Involvement of the spine in gout. *Radiology* 1972;103:311-12.
- Litvak J, Briney W. Extradural spinal depositions of urates producing paraplegia. *J Neurosurg* 1973;39:656-8.
- Reynolds AF, Wyler AR, Norris HT. Paraparesis secondary to sodium urate deposits in the ligamentum flavum. *Arch Neurol* 1976;33:795.
- Burnham J, Fraker K, Steinbach H. Pathologic fractures in an unusual case of gout. *Am J Roentgenol* 1977;129:1116-9.
- Wald SL, McLennan JE, Carroll RM, Segal H. Extradural spinal involvement by gout. *J Neurosurg* 1979;50:236-9.
- Magid SK, Bray GE, Anand A. Spinal cord compression by tophi in a patient with chronic polyarthritis: case report and literature review. *Arthritis Rheum* 1981;24:1431-4.
- Sequeira W, Bouffard A, Salgia K, Skosey J. Quadriplegia in tophaceous gout. *Arthritis Rheum* 1981;24:1428-30.
- Lagier R, MacGee W. Spondylodiscral erosions due to gout: anatomico-radiological study of a case. *Ann Rheum Dis* 1983;42:350-3.
- Leaney BJ, Calvert JM. Tophaceous gout producing spinal cord compression. *J Neurosurg* 1983;58:580-2.
- Aaron SL, Miller JDR, Percy JS. Tophaceous gout in the cervical spine. *J Rheumatol* 1984;11:862-5.
- Jacobs SR, Edeiken J, Rubin B, DeHoratius RJ. Medically reversible quadriplegia in tophaceous gout. *Arch Phys Med Rehabil* 1985;66:188-90.
- Varga J, Giampaolo C, Goldenberg DL. Tophaceous gout of the spine in a patient with no peripheral tophi: case report and review of the literature. *Arthritis Rheum* 1985;28:1312-15.
- Alarcon GS, Reveille JD. Gouty arthritis of the axial skeleton including the sacroiliac joints. *Arch Intern Med* 1987;147:2018-19.
- De Vries C, de Slegte RGM, Valk J. Spinal cord compression at C1-C2 level due to tophaceous gout (MRI imaging and CT cisternographic findings). *J Med Imaging* 1987;1:171-3.
- Downey PR, Brophy BP, Sage MR. Four unusual cases of spinal cord compression. *Australas Radiol* 1987;31:136-41.
- Van de Laar MAFJ, van Soesbergen RM, Matricali B. Tophaceous gout of the cervical spine without peripheral tophi. *Arthritis Rheum* 1987;30:237-8.
- Arnold MH, Brooks PM, Savvas P, Ruff S. Tophaceous gout of the axial skeleton. *Aust NZ J Med* 1988;18:865-7.
- Das De S. Intervertebral disc involvement in gout: brief report. *J Bone Joint Surg Br* 1988;70:671.
- Sabharwal S, Gibson T. Cervical gout. *Br J Rheumatol* 1988;27:413-4.
- Leventhal LJ, Levin RW, Bomalaski JS. Peripheral arthrocentesis in the work-up of acute low back pain. *Arch Phys Med Rehabil* 1990;71:253-4.
- Vervaeck M, De Keyser J, Pauwels P, Frecourt N, D'Haens J, Ebinger G. Sudden hypotonic paraparesis caused by tophaceous gout of the lumbar spine. *Clin Neurol Neurosurg* 1991;93:233-6.
- Vaccaro AR, An HS, Cotler JM, Ahmad S, Jordan AG. Recurrent cervical subluxations in a patient with gout and endstage renal disease. *Orthopedics* 1993;16:1273-6.
- Murshid WR, Moss TH, Ettles DF, Cummins BH. Tophaceous gout of the spine causing spinal cord compression. *Br J Neurosurg* 1994;8:751-4.
- Yasuhara K, Tomita Y, Takayama A, Fujikawa H, Otake Y, Takahashi K. Thoracic myelopathy due to compression by the epidural tophus: a case report. *J Spinal Disord* 1994;7:82-5.
- Fenton P, Young S, Prutis K. Gout of the spine. Two case reports and a review of the literature. *J Bone Joint Surg Am* 1995;77:767-71.
- Staub-Schmidt T, Chaouat A, Rey D, Bloch JG, Christmann D. Spinal involvement in gout. *Arthritis Rheum* 1995;1:139-41.
- Bonaldi VM, Duong H, Starr MR, Sarazin L, Richardson J. Tophaceous gout of the lumbar spine mimicking an epidural abscess: MR features. *Am J Neuroradiol* 1996;17:1949-52.
- Duprez TP, Malgheem J, Vande Berg BC, Noel HM, Munting EA, Maldague BE. Gout in the cervical spine: MR pattern mimicking diskovertebral infection. *Am J Neuroradiol* 1996;17:151-3.
- Ko PJ, Huang TJ, Liao YS, Hsueh S, Hsu RW. Recurrent spinal stenosis caused by tophaceous gout: a case report and review of literature. *Chang Gung Med J* 1996;19:272-6.
- Miller LJ, Pruett SW, Losada R, Fruauff A, Sagerman P. Clinical image. Tophaceous gout of the lumbar spine: MR findings. *J Comput Assist Tomogr* 1996;20:1004-5.



40. Clerc D, Marfeuille M, Labous E, Desmoulins F, Quillard J, Bisson M. Spinal tophaceous gout. *Clin Exp Rheumatol* 1998;16:621.
41. Dhote R, Roux FX, Bachmeyer C, Tudoret L, Daumas-Duport C, Christoforov B. *Clin Exp Rheumatol* 1997;15:421-3.
42. King JC, Nicholas C. Gouty arthropathy of the lumbar spine: a case report and review of the literature. *Spine* 1997;22:2309-12.
43. Gines R, Bates DJ. Tophaceous lumbar gout mimicking an epidural abscess. *Am J Emerg Med* 1998;16:216.
44. Peeters P, Sennesael J. Low-back pain caused by spinal tophus — a complication of gout in a kidney transplant recipient. *Nephrol Dial Transplant* 1998;13:3245-7.
45. Pfister AK, Schlarb CA, O'Neal JF. Vertebral erosion, paraplegia, and spinal gout. *Am J Roentgenol* 1998;17:1430-1.
46. Bret P, Ricci AC, Saint-Pierre G, et al. Thoracic spinal cord compression by a gouty tophus. Case report. Review of the literature. *Neurochirurgie* 1999;45:402-6.
47. Hausch R, Wilkerson M, Singh E, Reyes C, Harrington T. Tophaceous gout of the thoracic spine presenting as back pain and fever. *J Clin Rheumatol* 1999;6:335-41.
48. Kaye PV, Dreyer MD. Spinal gout: an unusual clinical and cytological presentation. *Cytopathology* 1999;10:411-4.
49. Kao MC, Huang SC, Chiu CT, Yao YT. Thoracic cord compression due to gout: a case report and literature review. *J Formos Med Assoc* 2000;99:572-5.
50. Meikelburg K, Rahimi AR. Gouty arthritis of the spine: clinical presentation and effective treatments. *Geriatrics* 2000;55:71-4.
51. Paquette S, Lach B, Guiot B. Lumbar radiculopathy secondary to gouty tophi in the filum terminale in a patient without systemic gout: case report. *Neurosurgery* 2000;46:986-8.
52. Thornton FJ, Torreggiani WC, Brennan P. Tophaceous gout of the lumbar spine in a renal transplant patient: a case report and literature review. *Eur J Radiol* 2000;36:123-5.
53. Barrett K, Miller ML, Wilson JT. Tophaceous gout of the spine mimicking epidural infection: case report and review of the literature. *Neurosurgery* 2001;48:1170-3.
54. St. George E, Hillier CE, Hatfield R. Spinal cord compression: an unusual neurological complication of gout. *Rheumatology Oxford* 2001;40:711-2.
55. Wang LC, Hung YC, Lee EJ, Chen HH. Acute paraplegia in a patient with spinal tophi: a case report. *J Formos Med Assoc* 2001;100:205-8.
56. Diaz A, Porhriel V, Sabatier P, et al. Tophaceous gout of the cervical spine, causing cord compression. Case report and review of the literature. *Neurochirurgie* 2003;49:600-4.
57. Souza AW, Fontenele S, Carrete H Jr, et al. Involvement of the thoracic spine in tophaceous gout. A case report. *Clin Exp Rheumatol* 2002;20:228-30.
58. Yen HL, Cheng CH, Lin JW. Cervical myelopathy due to gouty tophi in the intervertebral disc space. *Acta Neurochir Wien* 2002;144:205-7.
59. Draganescu M, Leventhal LJ. Spinal gout. Case report and review of literature. *J Clin Rheumatol* 2004;10:74-9.
60. Beier CP, Hartmann A, Woertgen C, et al. A large, erosive intraspinal and paravertebral gout tophus. Case report. *J Neurosurg Spine* 2005;3:485-7.
61. Celik SE, Gorgulu M. Tophaceous gout of the atlantoaxial joint. Case illustration. *J Neurosurg Spine* 2005;2:230.
62. Kelly J, Lim C, Kamel M, Keohane C, Keohane C, O'Sullivan M. Tophaceous gout as a rare cause of spinal stenosis in the lumbar region. Case report. *J Neurosurg Spine* 2005;2:215-7.
63. Mahmud T, Basu D, Dyson PH. Crystal arthropathy of the lumbar spine: a series of six cases and a review of the literature. *J Bone Joint Surg Br* 2005;87:513-7.
64. Yen PS, Lin JF, Chen SY, Lin SZ. Tophaceous gout of the lumbar spine mimicking infectious spondylodiscitis and epidural abscess: MR imaging findings. *J Clin Neurosci* 2005;12:44-6.
65. Wazir NN, Moorthy V, Amalourde A, Lim HH. Tophaceous gout causing atlanto-axial subluxation mimicking rheumatoid arthritis: a case report. *J Orthop Surg Hong Kong* 2005;13:203-6.
66. Alarcon-Segovia DA, Cetina JA, Díaz-Jouanen E. Sacroiliac joints in primary gout. Clinical and roentgenographic study of 143 patients. *Am J Roentgenol Radium Ther Nucl Med* 1973; 118:438-43.
67. Mantle B, Gross P, Lopez-Ben R, Alarcón GS. Hip pain as the presenting manifestation of acute gouty sacroiliitis. *J Clin Rheumatol* 2001;7:112-4.
68. Agudelo CA, Schumacher HR. The synovitis of acute gouty arthritis. A light and electron microscopic study. *Hum Pathol* 1973;4:265-79.
69. Sokoloff L. The pathology of gout. *Metabolism* 1957;6:230-43.
70. Resnick D. Gouty arthritis. In: Resnick D, editor. *Diagnosis of bone and joint disorders*. Philadelphia: W.B. Saunders; 2002:1521-40.
71. Chang IC. Surgical versus pharmacologic treatment of intraspinal gout. *Clin Orthop Relat Res* 2005;433:106-10.
72. Hsu CY, Shih TT, Huang KM, Chen PQ, Sheu JJ, Li YW. Tophaceous gout of the spine: MR imaging features. *Clin Radiol* 2002;57:919-25.
73. Hochberg MC, Thomas J, Thomas DJ, Mead L, Levine DM, Klag MJ. Racial differences in the incidence of gout. The role of hypertension. *Arthritis Rheum* 1995;38:628-32.
74. Kerr GS, Richards JS, Harris EN. Rheumatic diseases in minority populations. *Med Clin North Am* 2005;89:829-68.
75. Tkach S. Gouty arthritis of the spine. *Clin Orthop Relat Res* 1970;71:81-6.
76. Jajic I. Gout in the spine and sacro-iliac joints: radiological manifestations. *Skeletal Radiol* 1982;8:209-12.