

Fever of Unknown Origin

LIESBETH M. KAGER, MD, Department of Internal Medicine; BERTHE van ECK-SMIT, MD, PhD, Department of Nuclear Medicine; MANON C.J. SCHREUDER, MD, Department of Internal Medicine, Academic Medical Center, Amsterdam, The Netherlands. Address reprint requests to L.M. Kager, Department of Internal Medicine, Mail stop F4-222, Academic Medical Center, Meibergdreef 9, 1105 AZ Amsterdam, The Netherlands. E-mail: l.m.kager@amc.uva.nl. J Rheumatol 2008; 35:2276–7; doi:10.3899/jrheum.080461

Fever of unknown origin (FUO) is a challenging problem for the clinician despite recent advances in diagnostic tools and techniques. FUO is defined as temperature $> 38.3^{\circ}\text{C}$ on several occasions and lasting longer than 3 weeks, with a diagnosis that remains uncertain after 1 week of investigations in hospital¹. The history, physical examination, and imaging studies are key to making a diagnosis. We describe a female patient with FUO whose diagnosis, after 4 weeks of fever, ultimately was revealed by innovative imaging studies.

A 60-year-old woman presented with a 10-day history of constant fever, extreme fatigue, malaise, anorexia, and weight loss. On examination she had a temperature of 38.7°C . No further abnormalities were found. Laboratory evaluation revealed erythrocyte sedimentation rate (ESR) of

127 mm/h and C-reactive protein (CRP) 207.1 mg/l. White blood cell count was normal. Antinuclear antibodies and anti-double-stranded DNA antibodies could not be detected. Repeat cultures of blood, urine and feces, serologic testing for syphilis, and a tuberculin skin test were negative. A computed tomography scan of thorax and abdomen showed no abscesses, lymphoma, or other cause for the fever. A temporal artery biopsy was negative for giant-cell arteritis. During the 3-week investigation period she remained continuously febrile, with temperatures to 39.2°C .

Ultimately, a whole-body [^{18}F]fluorodeoxyglucose-positron emission tomography-computed tomography (PET-CT) scan revealed increased uptake of labeled deoxyglucose in the aortic wall, both carotid, subclavian, and iliac arteries

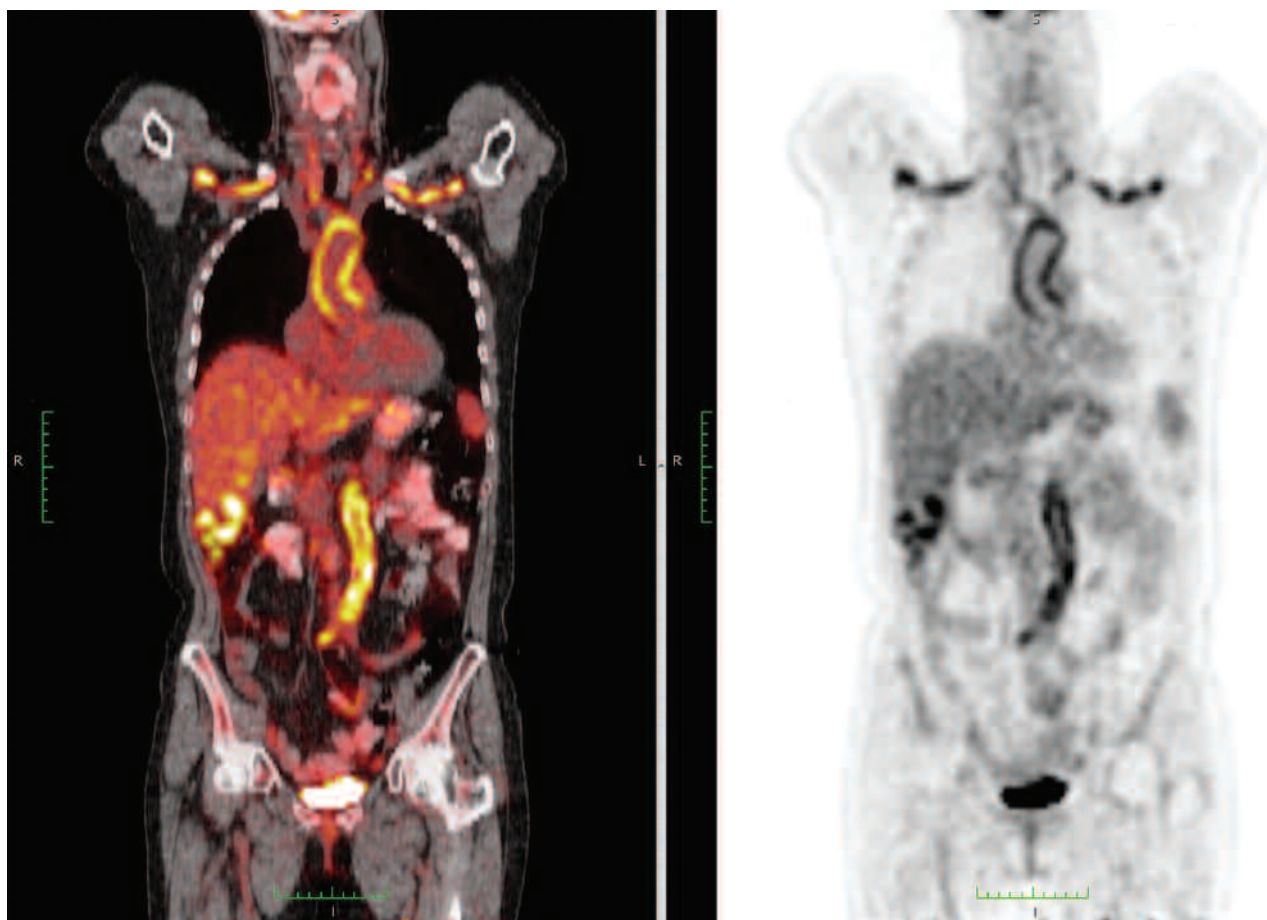

Figure 1. [^{18}F]fluorodeoxyglucose-PET-CT scan reveals increased uptake of labeled deoxyglucose in the aortic wall, both carotid, subclavian, and iliac arteries.

in keeping with Takayasu's arteritis (Figure 1). This rare large-vessel vasculitis of unknown etiology (incidence 2.6 per million in North America²) primarily affects the aorta and its main branches as well as the coronary and pulmonary arteries; it is often difficult to diagnose. Due to the nonspecific expression of the symptoms diagnosis is often delayed until the irreversible late occlusive stage³. New imaging techniques, such as [¹⁸F]FDG-PET, offer promising results in diagnosing Takayasu's arteritis earlier in the disease course⁴.

As no bruits or diminished pulsations of the brachial arteries were present, our patient was considered to be in the so-called "pre-pulseless phase" consistent with early disease. She was treated with prednisone 60 mg once daily and is recovering well. After 2 and 3 weeks of treatment the ESR

diminished to 51 mm/h and 28 mm/h, respectively, while the CRP was 53.3 mg/l and 15.2 mg/l, respectively. This case illustrates the value of a [¹⁸F]fluorodeoxyglucose-PET-CT scan in the diagnostic investigation of fever of unknown origin.

REFERENCES

1. Mourad O, Palda V, Detsky AS. A comprehensive evidence-based approach to fever of unknown origin. *Arch Intern Med* 2003;163:545-51.
2. Pipitone N, Versari A, Salvarani C. Role of imaging studies in the diagnosis and follow-up of large-vessel vasculitis: an update. *Rheumatology Oxford* 2008;47:403-8.
3. Andrews J, Mason JC. Takayasu's arteritis — recent advances in imaging offer promise. *Rheumatology Oxford* 2007;46:6-15.
4. Weyand CM, Goronzy JJ. Medium- and large-vessel vasculitis. *N Engl J Med* 2003;349:160-9.