

# Successful Treatment of Severe Behçet's Disease with Infliximab in an Italian Olympic Athlete

IGNAZIO OLIVIERI, LOREDANA LATANZA, SEBASTIANO SIRINGO, GIOVANNI PERUZ, and VALENTINA DI IORIO

**ABSTRACT.** An Italian Olympic athlete with a severe form of Behçet's disease was given infliximab. He had oral aphthosis, papulopustular and follicular lesions, and a bilateral cystoid macular edema. After the first 3 infusions, the mucocutaneous lesions disappeared and cystoid macular edema was much improved. Cyclosporine was stopped and the prednisone dose was progressively tapered until the cystoid macular edema disappeared. (J Rheumatol 2008;35:930-2)

*Key Indexing Terms:*

BEHÇET'S DISEASE INFLIXIMAB ANTI-TUMOR NECROSIS FACTOR- $\alpha$  INHIBITORS

Behçet's disease (BD) is a multisystem inflammatory disorder characterized by recurrent oral ulcers, genital ulcers, skin lesions, and ocular inflammation. It can also involve the central nervous system, the large vessels, the gastrointestinal tract, and the joints. The course of the disease is variable. However, it has been found that morbidity and mortality related to eye, vascular, and neurologic involvement are higher in male and young patients than in female and elderly patients<sup>1,2</sup>. The treatment of BD remains largely empirical and is based on immunosuppressives. Recently, the tumor necrosis factor- $\alpha$  (TNF- $\alpha$ ) blockers have provided additional tools for treatment of recalcitrant disease<sup>3-12</sup>. We treated an Italian Olympic athlete who had a severe form of BD with infliximab. He had a complete drug-induced remission and was able to return to competition.

## CASE REPORT

A 29-year-old athlete had missed the Olympic Games in Athens in 2004 because he had fallen ill with BD. His disease started in the autumn of 2003 with recurrent oral aphthosis, folliculitis, papulopustulosis, and fever. In the following months, epididymitis and erythema nodosum appeared. In February 2004, he had papilledema, and 2 months later a deep venous thrombosis involving the right saphena. In April 2004, he also developed

bilateral posterior uveitis and was given azathioprine 2.5 mg/kg/day and prednisone 25 mg/day in a Northern Italian rheumatologic center. In November 2004, he presented to the Rheumatology Department of Lucania. He had oral aphthosis, papulopustular and follicular lesions, and a bilateral cystoid macular edema, more severe in the left eye (Figure 1A). His visual acuity was 6/10 in the right eye and only 2/10 in the left. HLA typing disclosed the B51 antigen. We gave him 3 pulses of methylprednisolone 500 mg on alternate days and added cyclosporine 3 mg/kg/day to azathioprine. After 1 month, he returned with a 50% improvement of cystoid macular edema. The mucocutaneous lesions were still present. With his informed consent, we began intravenous infliximab therapy at a dose of 5 mg/kg at Weeks 0, 2, and 6 and every 2 months subsequently. Cystoid macular edema was present in both eyes and visual acuity was 7/10 in the right eye and 4/10 in the left. After the first 3 infusions, the mucocutaneous lesions disappeared and cystoid macular edema was much improved. His visual acuity was 10/10 in the right eye and 8/10 in the left. Cyclosporine was stopped and azathioprine was reduced to 0.7 mg/kg/day. This latter drug was maintained with the intention of reducing the immunogenicity of infliximab treatment and because there is no evidence for the efficacy of longterm infliximab monotherapy in BD uveitis<sup>11</sup>.

The prednisone dose was progressively tapered, and stopped in May 2005 when cystoid macular edema disappeared (Figure 1B). The disease remained in remission and in January 2006 he was taking part in competition again. The disease remains in complete remission with an infusion of infliximab every 8 weeks and 0.7 mg/kg/day azathioprine as a measure to limit the development of antibodies to infliximab.

## DISCUSSION

The aim of treatment of BD is the suppression of inflammation. Immunosuppressive agents are given to patients with severe symptoms and risk factors for an unfavorable disease progression. Young male patients are at increased risk of developing systemic complications carrying significant morbidity and mortality<sup>1,2</sup>. Anti-TNF- $\alpha$  agents have recently been shown to be effective treatment for serious manifestations of BD including retinal vasculitis and central nervous system involvement<sup>3-12</sup>. The results of infliximab therapy were particularly important in our patient to permit him to take part in athletic competitions. He has had longlasting remission with a 2.5 year duration of therapy with infliximab and azathioprine.

*From the Rheumatology Department of Lucania, San Carlo Hospital of Potenza and Madonna delle Grazie Hospital of Matera, Potenza and Matera; Service of Ocular Immunopathology, Department of Ophthalmology, A. Cardarelli Hospital, Naples; and Gastrointestinal Unit, Garibaldi Hospital, Catania, Italy.*

*I. Olivieri, MD, Consultant, Director; G. Peruz, MD, Researcher, Rheumatology Department of Lucania, San Carlo Hospital of Potenza and Madonna delle Grazie Hospital of Matera; L. Latanza, MD, Senior Registrar; V. Di Iorio, MD, Research Fellow, Service of Ocular Immunopathology, Department of Ophthalmology, A. Cardarelli Hospital; S. Siringo, MD, Senior Registrar, Gastrointestinal Unit, Garibaldi Hospital.*

*Address reprint requests to Dr. I. Olivieri, Rheumatology Department of Lucania, Ospedale S. Carlo, Contrada Macchia Romana 85100, Potenza, Italy. E-mail: ignazioolivieri@tiscalinet.it*

*Accepted for publication November 14, 2007.*



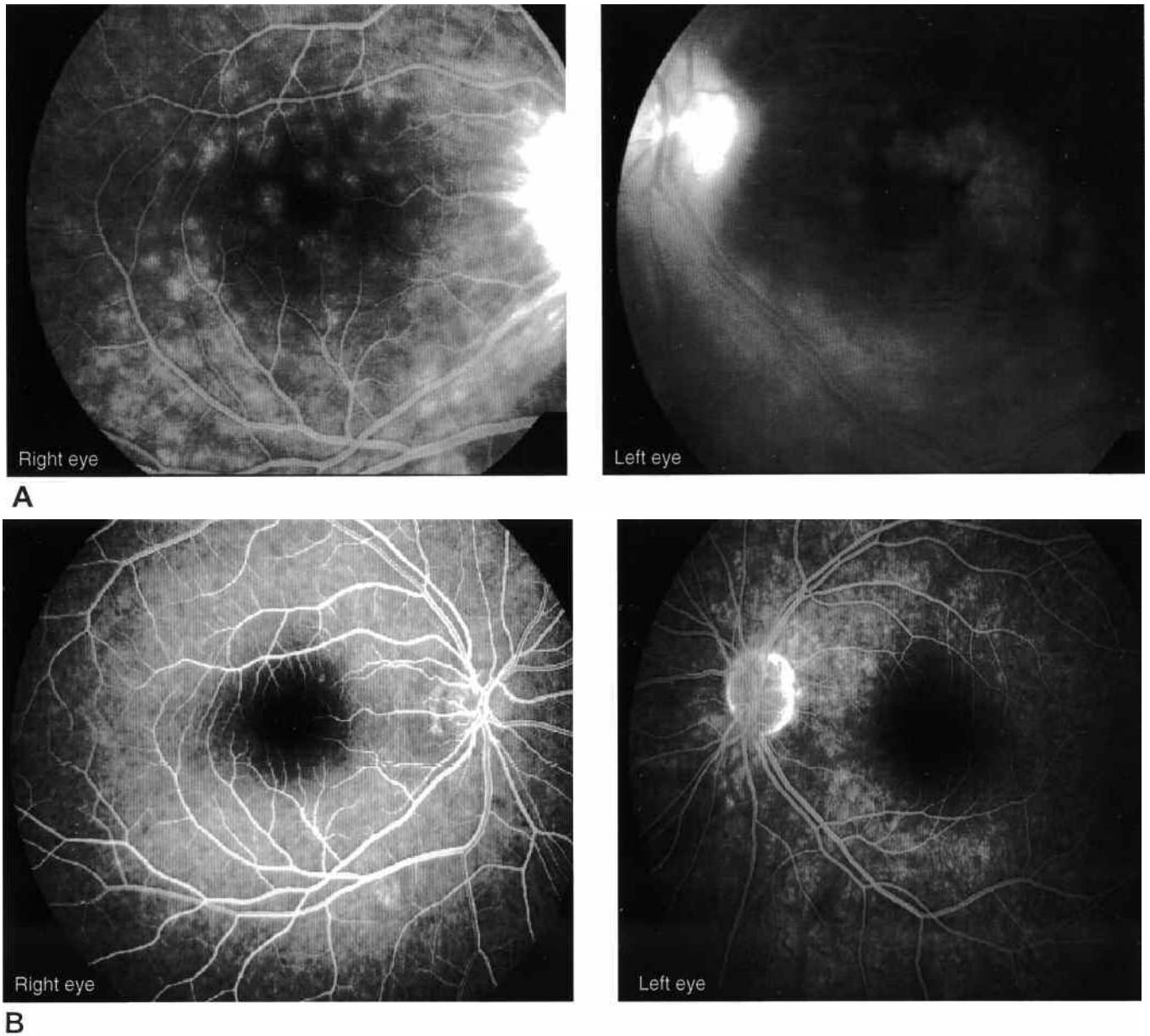

**Figure 1.** A. Fluorescein angiography performed in November 2004, showing swelling of the optic disc, cystoid macular edema, and leakage of retinal vessels. B. Fluorescein angiography in May 2005 shows complete disappearance of the findings.

A relapse of the disease is probable after stopping infliximab therapy. On the other hand, longterm use of the drug can result in side effects or drug resistance due to development of antichimeric antibodies to infliximab. Possible actions to reduce the risk of these events include decrease of the dosage of infliximab, or switching to the promising human monoclonal antibody adalimumab.

## REFERENCES

1. Kural-Seyahi E, Fresko I, Seyahi N, et al. The long-term mortality and morbidity of Behçet's syndrome: a 2-decade outcome survey of 387 patients followed at a dedicated center. *Medicine Baltimore* 2003;82:60-76.
2. Tugal-Tutkun I, Onal S, Altan-Yaycioglu R, Huseyin Altunbas H, Urgancioglu M. Uveitis in Behçet's disease: an analysis of 880 patients. *Am J Ophthalmol* 2004;138:373-80.
3. Pipitone N, Olivieri I, Cantini F, Triolo G, Salvarani C. New approaches in the treatment of Adamantiades-Behçet's disease. *Curr Opin Rheumatol* 2006;18:3-9.
4. Tugal-Tutkun I, Mudun A, Urgancioglu M, et al. Efficacy of infliximab in the treatment of uveitis that is resistant to treatment with the combination of azathioprine, cyclosporine, and corticosteroids in Behçet's disease: an open-label trial. *Arthritis Rheum* 2005;52:2478-84.
5. Lindstedt EW, Baarsma GS, Kuijpers RW, van Hagen PM. Anti-TNF-alpha therapy for sight threatening uveitis. *Br J Ophthalmol* 2005;89:533-6.
6. Ohno S, Nakamura S, Hori S, et al. Efficacy, safety, and

- pharmacokinetics of multiple administration of infliximab in Behçet's disease with refractory uveoretinitis. *J Rheumatol* 2004;31:1362-8.
7. Sfikakis PP, Kaklamanis PH, Elezoglou A, et al. Infliximab for recurrent, sight-threatening ocular inflammation in Adamantiades-Behcet disease. *Ann Intern Med* 2004;140:404-6.
  8. Melikoglu M, Fresko I, Mat C, et al. Short-term trial of etanercept in Behçet's disease: a double blind, placebo controlled study. *J Rheumatol* 2005;32:98-105.
  9. Pipitone N, Olivieri I, Padula A, et al. Infliximab for the treatment of neuro-Behçet's disease: a case series and review of the literature. *Arthritis Rheum* 2008;59:285-90.
  10. Fujikawa K, Aratake K, Kawakami A, et al. Successful treatment of refractory neuro-Behçet's disease with infliximab. *Ann Rheum Dis* 2007;66:136-7.
  11. Sfikakis PP, Markomichelakis N, Alpsoy E, et al. Anti-TNF therapy in the management of Behçet's disease — Review and basis for recommendations. *Rheumatology Oxford* 2007;46:736-41.
  12. Hatemi G, Bang D, Bodaghi B, et al. EULAR recommendations for the management of Behçet's disease. *Ann Rheum Dis* 2007;66 Suppl:44-5.