

Rituximab Treatment of Thrombotic Thrombocytopenic Purpura in the Setting of Connective Tissue Disease

TIMOTHY B. NIEWOLD, DEBORAH ALPERT, CARLA R. SCANZELLO, and STEPHEN A. PAGET

ABSTRACT. Thrombotic thrombocytopenic purpura (TTP) causes significant morbidity and mortality, and may be associated with connective tissue diseases (CTD). Some cases are refractory to plasma exchange and require immunosuppressive therapy. We describe 2 patients with CTD who had refractory TTP treated successfully with rituximab. Both patients also developed heparin-induced thrombocytopenia (HIT). The propensity of a patient with a CTD to develop autoantibodies to ADAMTS-13 and platelets likely explains the association of such a disease with TTP and HIT. Rituximab should be considered in this complex clinical setting, because it may decrease the production of multiple pathogenic autoantibodies. (J Rheumatol 2006;33:1194–6)

Key Indexing Terms:

THROMBOTIC THROMBOCYTOPENIC PURPURA
MONOCLONAL ANTIBODIES
THROMBOCYTOPENIA

CONNECTIVE TISSUE DISEASES
HEPARIN
SYSTEMIC LUPUS ERYTHEMATOSUS

Thrombotic thrombocytopenic purpura (TTP) is a clinical syndrome characterized by a classical pentad of thrombocytopenia, microangiopathic hemolytic anemia, renal failure, fever, and neurologic symptoms. Abnormally large von Willebrand multimers that can induce platelet aggregation and thrombosis are present in the plasma of patients with TTP¹. Von Willebrand multimers are normally cleaved by the metalloproteinase ADAMTS-13¹. Mutations in the ADAMTS-13 gene can cause familial TTP, and in sporadic cases acquired antibody inhibitors of the metalloproteinase have been demonstrated¹. TTP is associated with a number of connective tissue diseases (CTD), including systemic lupus erythematosus (SLE)², dermatomyositis³, scleroderma⁴, and others. An increased disease-related propensity to form autoantibodies to ADAMTS-13 may explain this association.

Rituximab has been used to treat refractory sporadic TTP⁵, as well as various autoimmune diseases⁶. We describe 2 cases of TTP associated with CTD that were treated successfully with rituximab. Interestingly, both patients also developed heparin-induced thrombocytopenia (HIT). To our knowledge, this is the first report of rituximab therapy for TTP associated with CTD, as well as the first report of HIT in the setting of TTP.

CASE REPORTS

Case 1. A 69-year-old woman presented with a 6-week history of shortness of

From the Department of Rheumatology, Hospital for Special Surgery, New York, New York.

T.B. Niewold, MD; D. Alpert, MD, PhD; C.R. Scanzello, MD, PhD; S.A. Paget, MD, FACP, FACR.

Address reprint requests to Dr. S.A. Paget, MD, Department of Rheumatology, Hospital for Special Surgery, 535 East 70th St., New York, NY 10021.

Accepted for publication February 13, 2006.

breath, symmetric proximal weakness, and polyarthritis of the metacarpophalangeal and proximal interphalangeal joints. Platelet count, creatinine, and urinalysis were normal. Erythrocyte sedimentation rate (ESR) was 107 mm/h (normal < 27 mm/h), rheumatoid factor was 116 IU/ml (< 20 IU/ml), creatine kinase (CK) was 505 U/l (30–135 U/l), and an antinuclear antibody (ANA) test was positive at a titer of 1:2560. Anti-Smith, anti-Ro, anti-La, anti-RNP, anti-dsDNA, anti-Jo1, and cryoglobulins were all negative, and thyroid studies were normal. Chest computerized tomography suggested interstitial lung disease, and electromyography was compatible with inflammatory muscle disease. She was diagnosed with an overlap CTD. She improved with intravenous methylprednisolone, and was discharged.

Three days later she was readmitted with fever, acute renal failure, thrombocytopenia, and schistocytes on peripheral blood smear (Table 1). Coagulation studies were normal. She was diagnosed with TTP and treated with plasma exchange, high dose intravenous methylprednisolone, and hemodialysis. Initially she improved; however, 5 days later her TTP recurred despite daily plasma exchange. She was given 2 doses of rituximab 375 mg/m² intravenously weekly for refractory TTP. She improved, and plasma exchange was discontinued. At this time, ADAMTS-13 activity was decreased to 31% (normal ≥ 67%) but no inhibitor was present.

She later had recurrent thrombocytopenia without hemolysis, accompanied by an intravenous catheter-related thrombosis. She had been receiving heparin, anti-platelet factor 4/heparin (anti-PF4) antibodies were positive, and she was diagnosed with HIT. Her platelet count improved taking lepirudin. She remained hemodialysis-dependent, and eventually died of line-related sepsis.

Case 2. A 32-year-old woman with a history of episodic TTP 2 years earlier was transferred to our hospital after suffering 2 discrete ischemic strokes in different vascular distributions. A transesophageal echocardiogram had suggested an aortic valve thrombosis and she was treated with unfractionated heparin. No arthritis, rash, or livedo reticularis was appreciated. Review of systems was positive for alopecia. She was anemic, thrombocytopenic, and had schistocytes on blood smear (Table 2). Her ANA titer was elevated at 1:640, and anti-Ro was 126 U (0–49 U). Anti-La, anti-Smith, anti-ribonucleoprotein, and anti-dsDNA antibodies were negative. Cytoplasmic and perinuclear antineutrophil cytoplasmic antibodies, anti-PF4 antibodies, anticardiolipin antibodies, and lupus anticoagulant assay were negative. Creatinine, ESR, and C3 and C4 complement levels were all normal.

She was diagnosed with SLE and probable recurrent TTP and was treated with high dose intravenous methylprednisolone and 4 days of plasma

Table 1. Laboratory data summary for Case 1.

Hospital Day	1	20 [‡]	22	23	25 [‡]	36 ^{‡‡}	40 ^{‡‡}	67
Hemoglobin, g/dl	11.1	8.1	7.1	9.0	8.5	10.2	10.6	11.3
Platelets, 1/nl	344	48	55	110	60	23	111	224
LDH, U/l		1220		665	1039	230		212
Anti-platelet factor 4, U						0.546		
ADAMTS-13 activity, %							31	
ADAMTS-13 inhibitor, U							< 0.4	

Reference values: Hemoglobin: 11.7–16.0 g/dl, platelets: 160–400/nl, LDH: 96–200 U/l, anti-platelet factor 4: 0.001–0.349 U, ADAMTS-13 activity: \geq 67%, ADAMTS-13 inhibitor: \leq 0.4 U. [‡] Plasma exchange initiated. ^{‡‡} Rituxan 375 mg/m² given.

Table 2. Laboratory data summary for Case 2.

Hospital Day	1 [‡]	3	10	15	22 [#]	26 [†]	###	57
Hemoglobin, g/dl	11.6	10.2	7.1*	10.2	9.9	10.2		13.0
Platelets, 1/nl	87	102	302	28	179	234		261
LDH, U/l	347	253	263	380	386	356		
Anti-platelet factor 4, U		0.094		0.453				
ADAMTS-13 activity, %				< 4				
ADAMTS-13 inhibitor, U				> 8.0				

Reference values: Hemoglobin: 11.7–16.0 g/dl, platelets: 160–400/nl, LDH: 96–200 U/l, anti-platelet factor four 0.001–0.349 U, ADAMTS-13 activity \geq 67%, ADAMTS-13 inhibitor \leq 0.4 U. [†] Hospital discharge day.

* Hemoglobin drop occurred in the setting of an acute right thigh hematoma. [‡] Plasma exchange initiated.

[#] Rituximab 375 mg/m² given. Heparin was started D6 and stopped D10.

exchange, and her platelet count increased (Table 2). She later had recurrent thrombocytopenia, increasing schistocytosis, and rising lactate dehydrogenase. Due to concern for HIT, her anticoagulant was switched to lepirudin. Anti-PF4 antibodies were newly positive. Her platelet count increased on lepirudin, however an ADAMTS-13 activity assay sent at time of her thrombocytopenia showed undetectable ADAMTS-13 activity with a high-titer inhibitor. Despite the improvement in platelet count, there was substantial laboratory evidence of ongoing immune-mediated TTP in addition to HIT. Therefore, it was felt that she required additional immunosuppression, and she was treated with rituximab 375 mg/m² intravenously. She received three additional weekly doses with sustained resolution of her thrombocytopenia.

DISCUSSION

The association of TTP with CTD has long been appreciated⁷; however, the exact incidence is unknown. When renal biopsy samples from 257 consecutive SLE patients with renal failure were examined, microangiopathy compatible with TTP was discovered in 4 samples⁸. The ADAMTS-13 assay is a new tool in the diagnosis of TTP, and its clinical utility is still being defined. ADAMTS-13 activity is expressed as a percentage of activity compared to normal, and an inhibitor is present if the addition of normal sera does not correct deficient activity. A study of 100 patients with TTP⁹ showed that 48% of patients had severely decreased ADAMTS-13 activity (< 10%), 24% had moderately reduced activity (10–46%), and 28% had normal activity. It is not known whether the assay is insensitive, or if patients with TTP can have truly normal ADAMTS-13 activity. Severely reduced ADAMTS-13 activity of < 10% is highly specific for TTP¹⁰, and is not seen in other thrombocytopenic disorders such as sepsis and HIT¹⁰.

Assessing the cause of thrombocytopenia in CTD can be challenging, because background immune-mediated thrombocytopenia is common. As illustrated by these 2 cases, a broad differential including TTP and HIT must be entertained, and these diagnoses may overlap in the same patient. Particularly in case 2, the diagnosis of recurrent TTP was uncertain, and ADAMTS-13 testing confirmed the diagnosis. In case 1 the patient had moderately reduced ADAMTS-13 activity, without a demonstrable ADAMTS-13 inhibitor. However, the test was performed following treatment with rituximab, which could have lowered the titer of an inhibitor⁵. Decreased ADAMTS-13 activity with an inhibitor has been described in an SLE patient with TTP, and disappearance of the inhibitor correlated with clinical improvement¹¹.

In patients with CTD who frequently produce autoantibodies, it is possible that the presentation of antigens from activated platelet aggregates in TTP during exposure to heparin may lead to both anti-ADAMTS-13 and anti-PF4 antibody formation (Figure 1). Rituximab could work by decreasing autoantibody production¹²; in fact rituximab has proven effective in other antibody-mediated diseases such as idiopathic thrombocytopenic purpura¹³. We suggest that rituximab is a reasonable therapeutic option for refractory thrombotic thrombocytopenic purpura in the setting of connective tissue disease.

REFERENCES

1. Levy GG, Motto DG, Ginsburg D. ADAMTS13 turns 3. *Blood* 2005;106:11-7.

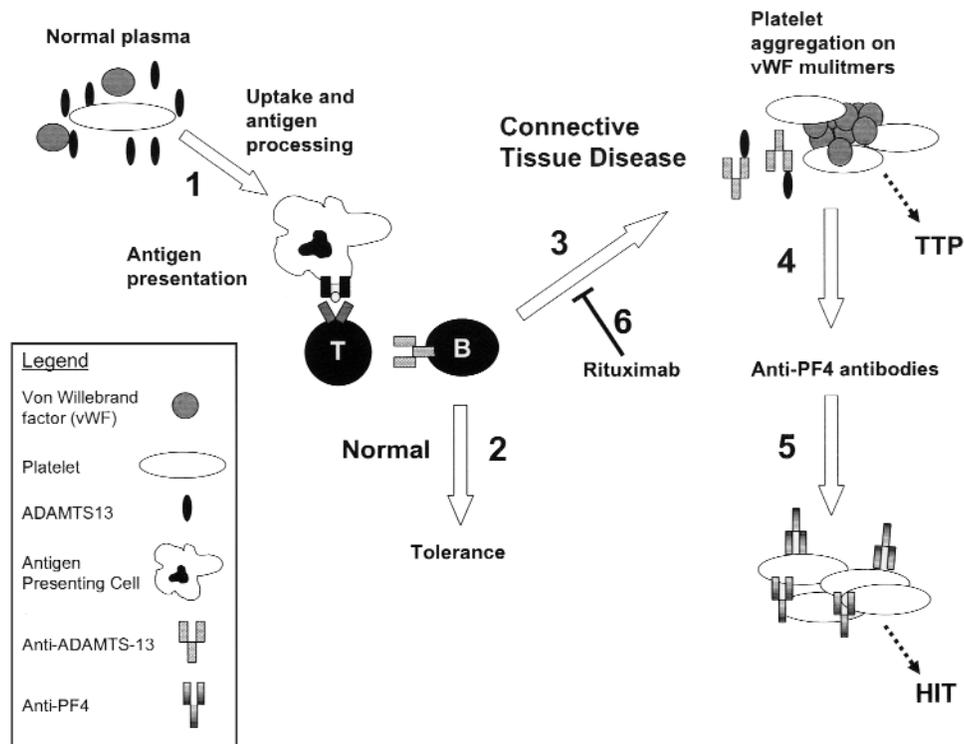

Figure 1. Potential mechanism for autoantibody production in thrombotic thrombocytopenic purpura (TTP) and heparin-induced thrombocytopenia (HIT). 1. Proteins from plasma are taken up by antigen presenting cells, and antigens are presented to T and B cells. 2. In the normal setting, tolerance is induced when antigens from the plasma are presented and no autoantibodies are formed. 3. In patients with connective tissue disease, according to the proposed mechanism, uptake and processing of normal plasma components result in autoantibody formation. Antibodies to ADAMTS-13 (ADAMTS-13 inhibitor) decrease ADAMTS-13 activity, resulting in large circulating von Willebrand multimers, platelet aggregation, and subsequent TTP. 4. The platelet aggregates formed in TTP are taken up by antigen presenting cells, and autoantibodies are formed against antigens on platelets, resulting in anti-PF4 antibodies. 5. Anti-PF4 antibodies cause platelet activation, aggregation, and HIT. 6. Rituximab interrupts the autoantibody production by depleting B cells.

- Vasoo S, Thumboo J, Fong KY. Thrombotic thrombocytopenic purpura in systemic lupus erythematosus: disease activity and the use of cytotoxic drugs. *Lupus* 2002;11:443-50.
- Miyaoka Y, Urano Y, Nameda Y, et al. A case of dermatomyositis complicated by thrombotic thrombocytopenic purpura. *Dermatology* 1997;194:68-71.
- Manadan AM, Harris C, Block JA. Thrombotic thrombocytopenic purpura in the setting of systemic sclerosis. *Semin Arthritis Rheum* 2004;34:683-8.
- Yomtovian R, Niklinski W, Silver B, Sarode R, Tsai HM. Rituximab for chronic recurring thrombotic thrombocytopenic purpura: a case report and review of the literature. *Br J Hematol* 2004;124:787-95.
- Looney RJ. B cells as a therapeutic target in autoimmune diseases other than rheumatoid arthritis. *Rheumatology* 2005;44 Suppl 1:ii13-ii17.
- Musio F, Bohlen EM, Yuan CM, Welch PG. Review of thrombotic thrombocytopenic purpura in the setting of systemic lupus erythematosus. *Semin Arthritis Rheum* 1998;28:1-19.
- Manadan AM, Harris C, Schwartz MM, Block JA. The frequency of thrombotic thrombocytopenic purpura in patients with systemic lupus erythematosus undergoing kidney biopsy. *J Rheumatol* 2003;30:1227-30.
- Peyvandi F, Ferrari S, Lavoretano S, Canciani MT, Mannucci PM. Von Willebrand factor cleaving protease (ADAMTS-13) and ADAMTS-13 neutralizing autoantibodies in 100 patients with thrombotic thrombocytopenic purpura. *Br J Hematol* 2004;127:433-9.
- Bianchi V, Robles R, Alberio L, Furlan M, Lammle B. Von Willebrand factor-cleaving protease (ADAMTS13) in thrombocytopenic disorders: a severely deficient activity is specific for thrombotic thrombocytopenic purpura. *Blood* 2002;100:710-3.
- Rick ME, Austin H, Leitman SF, Krizek DM, Aronson DL. Clinical usefulness of a functional assay for the von Willebrand factor cleaving protease (ADAMTS-13) and its inhibitor in a patient with thrombotic thrombocytopenic purpura. *Am J Hematol* 2004;75:96-100.
- Edwards JCW, Szczepanski L, Szechinski J, et al. Efficacy of B-cell-targeted therapy with rituximab in patients with rheumatoid arthritis. *N Engl J Med* 2004;350:2572-81.
- Braendstrup P, Bjerrum OW, Nielsen OJ, et al. Rituximab chimeric anti-CD20 monoclonal antibody treatment for adult refractory idiopathic thrombocytopenic purpura. *Am J Hematol* 2005;78:275-80.